Research Article



Suspected LeukoencephalopathyAssociated with Parvovirus Infection in a White Shaker with Parvoviral Enteritis and Neosporosis

ERDEM GÜLERSOY^{1*}, MEHMET BURAK ATEŞ², SÜLEYMAN SERHAT İYIGÜN³, ZEYNEP ÇELIK², MEHMET MADEN³

¹Harran University, Faculty of Veterinary Medicine, Department of Internal Medicine, Şanlıurfa, Turkey; ²Selçuk University, Faculty of Veterinary Medicine, Department of Pathology, Konya, Turkey; ³Selçuk University, Faculty of Veterinary Medicine, Department of Internal Medicine, Konya, Turkey.

Abstract | In this report, suspected leukoencephalopathy associated with parvovirus infection, parvoviral enteritis and *Neosporosis* were defined in a four-week-old, male, white Maltese Terrier. Based on the signalment and specific clinical findings, the dog was identified as a White Shaker at the very beginning. Clinical examinations revealed gastroenteritis findings such as vomiting, diarrhea and neurological findings such as quadriplegia, tremors and seizures that exacerbate with stimulation. Severe base excess with metabolic acidosis, anemia and elevated liver enzyme levels were determined in the laboratory analyzes. A diagnosis of parvoviral enteritis and a definition of White Shaker were made as a result of clinical and laboratory analyzes. Despite treatment, the dog died on the hospitalization day. A necropsy revealed multifocal non purulent meningoencephalitis, microgliosis and necrosis in the central nervous system; mild lymphohistiocytic cell infiltration, degeneration and desquamation in the gastrointestinal system; hyperemia, severe edema and interstitial pneumonia in the respiratory system. Also, a large number of *Neospora* tachyzoites were detected in the cerebrum. As a result, a diagnosis of parvoviral enteritis complicated by *Neosporosis* was confirmed and leukoencephalopathy associated with parvovirus infection was suspected. It was concluded that performing CSF analysis along with observation of specific neurological findings may provide useful information in the differential diagnosis of dogs that affected with parvoviral enteritis with neurological findings.

Keywords | Leukoencephalopathy, Parvovirus, Neosporosis, White shaker, Dog

Received | April 23, 2021; Accepted | May 11, 2021; Published | September 29, 2021

*Correspondence | Erdem Gülersoy, Harran University, Faculty of Veterinary Medicine, Department of Internal Medicine, Sanhurfa, Turkey; Email: egulersoy@ harran.edu.tr

Citation | Gülersoy E, Ateş MB, İyigün SS, Çelik Z, Maden M (2021). Suspected leukoencephalopathy associated with parvovirus infection in a white shaker with parvoviral enteritis and *Neosporosis*. Res J. Vet. Pract. 9(3): 24-29.

DOI | http://dx.doi.org/10.17582/journal.rjvp/2021/9.3.24.29 ISSN | 2308-2798

Copyright © 2021 Gülersoy et al. This is an open access article distributed under the Creative Commons Attribution License, which permits unrestricted use, distribution, and reproduction in any medium, provided the original work is properly cited.

INTRODUCTION

The mortality rate in puppies of 7–8 weeks of age is high, estimated to account for 20% of all neonates. The 75–90% of neonatal deaths occur due to hypoxia, hypothermia, hypoglycemia and infectious diseases during the first 3 weeks (Mila et al., 2012; Münnich and Küchenmeister, 2014). Infectious diseases associated with high mortality in neonatal dogs that can cause gastrointestinal and neurological symptoms can be listed as *Canine Parvo*- virus causing hemorrhagic enteritis, myocarditis and leukoencephalopathy (Schaudien et al., 2010); Canine Distemper Virus causing respiratory disorders and demyelinated leukoencephalitis (Buragohain et al., 2017; Gülersoy et al., 2020) and protozoal diseases such as *Toxoplasma gondii*, *Neospora Caninum* and *Sarcocystis spp*. (Dubey et al., 1995; Gaitero et al., 2006) which are characterized by meningoencephalomyelitis, polymyositis and polyradiculoneuritis, especially in immunosuppressive patients (Vandevelde and Cachin, 1993; Sykes, 2014). White Shaker Syndrome is a

September 2021 | Volume 9 | Issue 3 | Page 24

Research Journal of Veterinary Practitioners

neurologic disease causing quadriplegia, generalized tremor and seizures that exacerbate with stimulation (Bagley, 1991) mostly in white and small dog breeds such as Maltese or West Highland White Terriers. The tremors are exaggerated by excitement, handling and high levels of stress. Although some affected dogs may have constant tremors, they remain alert and responsive to their owners and environment (Bagley et al., 1993). Many movement disorders identified both in human and animals have a specific underlying etiology. Tremor, which is the most common involuntary movement disorder, can result from lesions of numerous areas within the body such as basal nuclei of the extrapyramidal system, cerebellum and diffuse neuronal cell bodies (Bagley, 1991).

Among protozoal diseases, Neosporosis is one of the most important infectious agent in domestic animals and livestock. The potential of Neospora caninum to infect humans is still unknown. Although Neospora caninum antibodies were detected in serum samples of people with various diseases causing immunosuppression such as HIV, neither DNA nor parasite isolation was reported (Sykes, 2014). The agent is transmitted by two main ways: vertical, in the last period of pregnancy (transplacental) and horizontal (transmammary) (Silva and Machado, 2016). Although the ages of affected dogs has been reported to be differ between 5 weeks to 15 years, the majority of cases are observed in dogs under 1 year old (Sykes, 2014). Characteristic clinical findings are progressive paraplegia / quadriplegia, fecal and urinary incontinence, cervical weakness, dysphagia, cranial nerve dysfunction, along with pneumonia or hepatic damage and polymyocytosis. In the differential diagnosis of the diseases that cause similar symptoms, laboratory analysis including complete blood count (CBC) and serum biochemistry measurements, cerebrospinal fluid analysis and microscopic fecal examinations, and imaging techniques such as ultrasonography, radiography, magnetic resonance and computerized tomography are essential (Bagley, 1991; Bagley et al., 1993).

In this report, ante mortem differential diagnosis of a fourweek-old Maltese Terrier defined as White Shaker with severe gastrointestinal and neurological findings is presented. Final diagnosis of parvoviral enteritis complicated with *Neosporosis* was confirmed by post mortem examinations. Also, leukoencephalopathy associated with parvovirus infection was considered as a condition to contribute to the neurological symptoms.

CASE PRESENTATION

A four-week-old, male, white Maltese Terrier dog was admitted to Animal Hospital of Selcuk University Faculty of Veterinary Medicine, with symptoms such as anorexia, weight loss, diarrhea, vomiting, inability to stand, tremors, head tilt and urinary incontinence (Figure 1). In the anamnesis, it was learned from the owner that the dog was unvaccinated, adopted from a breeder a week before, had low appetite since the day it was adopted, and for the last few days before admission, had vomiting and diarrhea. Also, difficulty in standing up and urinary incontinence were noticed by the owner. During physical examination, it was observed that the dog was quadriplegic and had tremor and seizures that exacerbate with stimulation. Also, dehydration (severe enophtalmia and considerable loss of skin turgor), hypothermia (37.3 °C), tachycardia (124 bpm), tachypnea (48 breaths / minute) and hypotension (88 mmHg systolic, 52 mmHg diastolic, 64 mmHg MAP) with pale and dry mucous membranes were observed.



Figure 1: Physical appearance of the dog and difficulty in standing

LABORATORY ANALYSIS

Complete blood count, blood gases and serum biochemistry measurements, cerebrospinal fluid (CSF) analysis as well as Canine Parvovirus, Canine Distemper Virus and Toxoplasma rapid test applications and microscopic fecal sediment examination were performed. Severe base excess (BE: -12.1 mmol / L) with metabolic acidosis (pH: 7.12) in blood gases (ABL90 Flex Radiometer® Automatic Analyzer, Denmark); anemia (RBC: 4.63 M / mm³) in CBC analysis (MS4e® Melet Schloesing Laboratoires, France); elevated AST (589 U / L), ALT (721 U / L), CPK (2196 U/L) and LDH (724 U/L) levels in serum biochemistry (BT 3000 plus® Biotecnica Instruments SpA autoanalyzer, Italy) were determined. Other parameters were within reference ranges. No parasite eggs were found in fecal microscopic examination. Negative Canine Distemper Virus (Quicking Biotech CDV Ag Rapid Test®, China) and Toxoplasma rapid test (Quicking Biotech Toxo Ag Rapid Test®, China) results whereas positive Canine Parvovirus rapid test (ASAN PHARM® Canine Parvo Virus CPV Ag / CPV Rapid Test, Korea) were determined. While no abnormal findings were observed in the CSF strip analysis, a few erythrocytes along with lymphocytic pleocytosis were observed in sediment examination (light microscope x100 magnification, Olympus®, USA). Blood gases and CBC findings are presented in Table 1, serum biochemis



Table 1: Blood gases and hemogram findings

Blood Gases	Values	Reference	Hemogram	Values	Reference
pH	7,124	7.31-7.42	WBC	10,5	6-17 m/mm ³
pCO ₂	52,4	29-42 mmHg	Lym	4,7	0.6-5.1 m/mm ³
pO ₂	35,5	85-95 mmHg	Mon	2,01	0.1-1.7 m/mm ³
К	3,3	3.6-5.5 mmol/L	Gra	3,79	3-13.6 m/mm ³
Na	139	139-154 mmol/L	RBC	4,63	5.5-8.5 M/mm ³
Ca	0,86	2.2-3 mmol/L	MCV	69,4	58-73 fl
Cl	107	102-120 mmol/L	MCH	21,5	19.5-24.5 pg
Lactate	0,9	0-2 mmol/L	MCHC	31,1	28-40 g/dL
Base excess	-12,1	-4-4 mmol/L	Hct	32,1	35-55 %
HCO ₃	14,4	17-24 mmol/L	Hb	9,1	10-18 g/dL

pH: Power of hydrogen, pCO2: partial pressure of carbondioxide, pO2: partial pressure of oxygen, K: potassium, Na: sodium, Ca: calcium, Cl: chlorine, HCO3: bicarbonate, WBC: leukocyte, Lym: lymphocyte, Mon: monocyte, Gra: granulocyte, RBC: red blood cells, MCV: mean corpuscular volume, MCH: mean corpuscular haemoglobin, MCHC: mean corpuscular haemoglobin concentration, Hct: hemotocrit, Hb: haemoglobin

try findings are presented in Table 2. Lymphocytic pleocytosis (>5 cells / mm³) in CSF is shown in Figure 2.



Figure 2: Lymphocytic pleocytosis in CSF examination. Blue arrows indicate lymphocytes

DIFFERENTIAL DIAGNOSIS

As a result of clinical and laboratory analyzes, *Canine Distemper virus* (Buragohain et al., 2017; Gülersoy et al., 2020); leukoencephalopathy associated with parvovirus infection (Schaudien et al., 2010); suppurative / non suppurative meningoencephalitis or bacterial encephalitis (Sykes, 2014); White Shaker Syndrome based on signalment and specific clinical findings (Bagley, 1991; Bagley et al., 1993) and protozoal agents such as *Sarcocystis spp., Toxoplasma gondii* and *Neospora caninum* (Schuyter et al., 2013) were considered in differential diagnosis.

TREATMENT AND OUTCOME

The dog was hospitalized in an intensive care unit and monitored continuously. Treatment protocol consisted of administrations of oxygen therapy via nasal catheter (50 ml/kg min), respiratory stimulant (Doxapram, Doxoprol®, 5 mg/kg), intravenous fluid therapy (Lactated Ringer, Eczacıbaşı®, 60 ml/kg), antibiotic (Trimethoprim–sulfona mide, Bactrim®, 20 mg/kg), antiemetic (Metoclopramide, Nastifran® 0,4 mg/kg), H₂ receptor antagonist (Ranitidine, Ranixel®, 2 mg/kg), mucolytic (N-Acetyl Cysteine, Nacosel®, 100 mg/kg), vitamin and mineral supplement (Duphalyte[®], 10 ml/kg) and anticonvulsant (Sodium valproate, Depakin[®], 20mg/kg). Unfortunately, the dog died about an hour after the treatment. Necropsy was performed.

Table 2: Serum biochemistry findings

Serum Chemistry	Values	Range
BUN	12,3	4.70-7.30 mg/dl
Creatinine	0,5	0.8-1.8 mg/dl
AST	589	10-80 U/L
ALT	721	10-80 U/L
ALP	49	10-80 U/L
Amylase	568	500-1800 U/L
Glucose	149	70-150 mg/dl
LDH	724	75-490 U/L
Total Bilirubin	0,5	0.1-0.6 mg/dl
Direct Bilirubin	0,1	0-0.3 mg/dl
Phosphorus	6,3	1.8-6.4 mg/dl
Albumin	2,5	2.1-3.9 g/dl
Cholesterol	189	90-205 mg/dl
Calcium	10,4	8-10.7 mg/dl
Triglycerides	28	10-114 mg/dl
Magnesium	1,6	1.5-3.5 mg/dl
GGT	6	1-10 U/L
Total Protein	5,6	5.4-7.8 g/d1
СРК	2196	50-450 U/L

BUN: Blood urea nitrogen, AST: aspartate aminotransferase, ALT: alanine transaminase, ALP: alkaline phosphatase, LDH: lactate Dehydrogenase, GGT: gamma-glutamyl transferase, CPK: creatine phosphokinase

Necropsy Findings

In the macroscopic examination of the necropsy; a clot in the left ventricle of the heart, serosanguinous fluid in the

Research Journal of Veterinary Practitioners

abdominal cavity, enteritis characterized by a mucoid content and petechiae in the duodenum, proximal 1/3 of the jejunum and the distal parts of the secum, congestion in the liver and hyperemia in the hemispheres were observed. Internal and central nervous system organs were sampled and were fixed in 10% buffered formaldehyde solution for 36 hours. Subsequently, all tissues were embedded in paraffin through routine tissue follow-up processes. Sections taken at 5 micron thickness were stained with hematoxylin-eosin (HE) and Periodic acid Schiff's (PAS).

Microscopic examination revealed degeneration and desquamation in the intestinal epithelium, mild lymphohistiocytic cell infiltration into the lamina propria layer and epithelial cell debris presence with cystization in the intestinal lumen. In the interalveolar septum of the lungs, hyperemia, severe edema along with interstitial pneumonia were observed. In the liver, severe dissociation and hydropic degeneration of hepatocytes and disseminated multifocal mononuclear cell infiltration to the parenchyma were detected. Also, a gap was observed in the lymphoid foci in the mediastinal and mesenterial lymph nodes. Most prominent histopathological findings were seen in the central nervous system (cerebrum, cerebellum, brain stem). Multifocal non purulent meningoencephalitis, microgliosis, necrosis and perivascular cuffing were remarkable in these regions. In addition, a large number of Neospora tachyzoites were detected mostly in the cerebrum. It was also observed that PAS reaction of these tachyzoites were positive. The necropsy findings are presented in Figure 3.

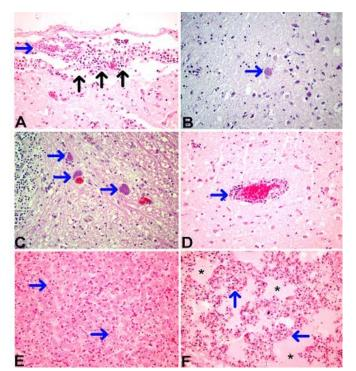

Figure 3: Necropsy findings

DISCUSSION

Canine parvovirus infection is a fatal, highly contagious disease that can cause acute hemorrhagic gastroenteritis, myocarditis, leukodystrophy, hypomyelination and leukoencephalitis, especially in young dogs (Schaudien et al., 2010; Gulersoy et al., 2020). In cases of leukoencephalopathy associated with parvovirus infection, mild to moderate lymphohistiocytic meningitis with focal lymphohistiocytic leukoencephalitis, vacuolization, and microgliosis and necrosis in cerebrum, cerebellum and brain stem have been reported (Schaudien et al., 2010). Also, elevated AST, CPK, ALT, ALP and GGT levels in serum biochemistry, increased number of nucleated cells (> 10 cells / mm³) and lymphocytic pleocytosis (> 5 cells / mm³) were reported in CSF examination. It was reported that the cause of death is usually associated with myocarditis, respiratory disease or hepatic dysfunction (Dubey et al., 1995; Gaitero et al., 2006; Sykes, 2014). The predominant histological and gross macroscopic findings in necropsy are reported to be non suppurative encephalomyelitis, polyradiculoneuritis, myocarditis, hepatitis and myositis (Knowler and Wheeler, 1995).

In the present report, diagnosis of parvoviral enteritis was made on the basis of clinical and laboratory examinations together with rapid antigen test result. Leukoencephalopathy associated with parvovirus infection was suspected as a result of lymphocytic pleocytosis presence determined by the CSF analysis. The diagnosis of parvoviral enteritis was confirmed post-mortem by prominent histopathological findings such as petechiae in the duedonum and jejenum. Suspicion of leukoencephalopathy associated with parvovirus infection was made based on CSF analysis and histopathological findings. Besides, on histopathological examination of cerebrum, Neospora tachyzoites were identified by positive Periodic acid-Schiff's (PAS) reaction. In the present report, the transmission was considered to be vertical since the dog was 4 weeks old. As the dam can be asymptomatic, it was emphasized that dogs should never come into contact with bovine placental materials and aborted fetuses (Silva and Machado, 2016). Also, elevated liver enzyme levels were interpreted due to liver congestion and necrosis that may develop as a result of the infiltration of tachyzoites into hepatocytes, sinusoidal endothelium and Kupffer cells. Moreover, circulatory disorders and insufficient tissue perfusion caused by parvoviral enteritis due to dehydration was observed (Donahoe et al., 2015; Gulersoy et al., 2020). In addition, elevated LDH and CPK levels were interpreted as a result of muscle damage / necrosis due to inflammatory myositis (Buragohain et al., 2017; Schuyter et al., 2013) (Table 2). The findings of the present report, which were either associated with dogs with leukoencephalopathy associated with parvovirus



Research Journal of Veterinary Practitioners

tions. SSI conducted the treatment protocol. All authors

infection or *Neosporosis*, were consistent with the previous reports (Bagley et al., 1993; Dubey et al., 1995; Dewey and da Costa, 2015; Gülersoy et al., 2020).

White Shaker Syndrome is a neurologic disease seen primarily in dogs with white coats, particularly in West Highland White Terriers and Maltese Terriers. Affected dogs have a very unique generalized tremor (unintentional, rhythmic muscle movements) and typically are 5 months to 3 years old when the disease is first recognized (Bagley et al., 1993). The diagnosis of White Shaker was made based on the dog's history, signalment, age at onset and specific symptoms such as unique generalized tremors and seizures that exacerbate with stimulation. Also, laboratory findings such as elevated CPK, AST and ALT levels in serum biochemistry along with generally normal CBC and lymphocytic infiltrates in the cerebrum and cerebellum are reported (Sykes, 2014; Dewey and da Costa, 2015). In the present report, definition of White Shaker was made at the very beginning based on signalment and specific clinical symptoms and confirmed histopathologically.

The limitations of this case report are that the parvovirus antigen could not be detected immunohistochemically and advanced imaging techniques could not be used due to agonal status of the dog. Also, it could not be determined which of the detected diseases affected the clinical course most. Therefore, more studies are needed on naturally occurring *Neosporosis* and leukoencephalopathy associated with parvovirus infection cases in White Shakers.

CONCLUSION

In this report, suspected leukoencephalopathy associated with parvovirus infection, parvoviral enteritis and *Neosporosis* were defined in a White Shaker. The aforementioned diseases were confirmed histopathologically, except for leukoencephalopathy associated with parvovirus infection. Thus, it was concluded that more studied are needed on leukoencephalopathy associated with parvovirus infection and CSF analysis along with observation of specific neurological findings may provide useful information in the differential diagnosis of dogs that affected with parvoviral enteritis with neurological findings.

CONFLICT OF INTEREST

The authors declare no conflict of interest.

AUTHORS CONTRIBUTION

EG and MM designed and wrote the manuscript. MBA and ZÇ did the necropsy and histopathologic examina-

read and approved the final version of the manuscript.

REFERENCES

- •Bagley RS (1991). Tremor syndromes in dogs: Diagnosis and treatment. J. Small Anim. Pract. 33: 485-490. https://doi.org/10.1111/j.1748-5827.1992.tb01030.x
- Bagley R, Kornegay J, Wheeler S, Plumer S, Cauzinille L (1993). Generalized tremors in Maltese: clinical findings in seven cases. J. Amer. Anim. Hosp. Assoc. 29: 141-145.
- Buragohain M, Goswani S, Kalita DJ (2017). Clinicopathological findings of canine distemper virus infection in dogs. J. Entomol. Zool. Stud. 5(6): 1817-1819.
- •Dewey CW, da Costa RC (2015). Practical Guide to Canine and Feline Neurology, 3rd Edition. Wiley Blackwell.
- Donahoe SL, Lindsay SA, Krockenberger M, Phalen D, Šlapeta J (2015). A review of *Neosporosis* and pathologic findings of *Neospora caninum* infection in wildlife. Int. J. Parasitol. Parasites Wildl. 24;4(2): 216-38. https://doi.org/10.1016/j. ijppaw.2015.04.002
- Dubey JP, Metzger JR FL, Hattel AL, Lindsay DS, Fritz DL (1995). Canine Cutaneous *Neosporosis*: clinical improvement with clindamycin. Veterinary Dermatology. 6: 37-43. https:// doi.org/10.1111/j.1365-3164.1995.tb00039.x
- Gaitero L, Anor S, Montoliu P, Zamora A, Pumarola M (2006). Detection of *Neospora caninum* Tachyzoites in Canine Cerebrospinal Fluid. J. Vet. Intern. Med. 20: 410–414. https://doi.org/10.1111/j.1939-1676.2006.tb02877.x
- Gülersoy E, Ok M, Sevinç M, Durgut MK, Naseri A (2020). A Case of A 13-Year-Old Dog with Old Dog Encephalitis: A Rare Form of Canine Distemper. Kocatepe Vet. J. 13(2): 224-227. https://doi.org/10.30607/kvj.610338
- Gulersoy E, Ok M, Yildiz R, Koral E, Ider M, Sevinc M, Zhunushova A (2020). Assessment of intestinal and cardiacrelated biomarkers in dogs with parvoviral enteritis. Polish J. Vet. Sci. 23(2): 211–219.
- Knowler C, Wheeler SJ (1995). *Neospora caninum* infection in three dogs. J. Small Anim. Pract. 36: 172-177. https://doi.org/10.1111/j.1748-5827.1995.tb02875.x
- Mila H, Grellet A, Chastant-Maillard S (2012). Prognostic value of birth weight and early weight gain on neonatal and pediatric mortality: a longitudinal study on 870 puppies. (Program and Presented at the 7th International Symposium on Canine and Feline Reproduction), Whistler, Canada 20: 163-164.
- •Münnich A, Küchenmeister U (2014). Causes, diagnosis and therapy of common diseases in neonatal puppies in the first days of life: cornerstones of practical approach. Reprod. Domest. Anim. 49: 64-74. https://doi.org/10.1111/ rda.12329
- Schaudien D, Polizopoulou Z, Koutşnas A, Schwab S, Porombka D, Baumgartner W, Herden C (2010). Leukoencephalopathy Associated with Parvovirus Infection in Cretan Hound Puppies. J. Clin. Microbiol. 3169–3175. https://doi. org/10.1128/JCM.01582-09
- Schuyter T, De Cock H, Lemmens P (2013). Cutaneous Neosporosis in an adult dog in Belgium. Vlaams Diergeneeskundig Tijdschrift. 82: 59-62. https://doi. org/10.21825/vdt.v82i2.16710
- Silva RC, Machado GP (2016). Canine *Neosporosis*: perspectives on pathogenesis and management. Vet. Med. Res. Rep. 7:





Research Journal of Veterinary Practitioners

59-70. https://doi.org/10.2147/VMRR.S76969

- Sykes JE (2014). Neosporosis. In: Sykes JE, editor. Canine and Feline Infectious Diseases. 1st ed. St Louis, Elsevier, USA, 1: 704–712. https://doi.org/10.1016/B978-1-4377-0795-3.00073-9
- Vandevelde M, Cachin M (1993). The neurologic form of canine distemper. Kirk, RW, Bonagura JD, Current veterinary therapy, Small animal practice. Philadelphia, Saunders, USA, 11: 1003-1007.

