Research Article



Evaluation of the Effects of Lipoic Acid and *Spirulina platensis* on Manganese-Induced Neurotoxicity in a Rat Model

FATMA IBRAHIM^{1*}, MAHMOUD A. NOMIER¹, MOHAMED A. SHAHEEN², LAILA M.E. SABIK¹

¹Department of Forensic Medicine and Clinical Toxicology, Faculty of Medicine, Zagazig University, Zagazig, Egypt; ²Department of Histology and Cell Biology, Faculty of Medicine, Zagazig University, Zagazig, Egypt.

Abstract | The aim of this study is to explore the ameliorative effects of α -lipoic acid (ALA) and/or *Spirulina platensis* (SP) against manganese (Mn)-induced brain damage. Sixty-four rats were classified into eight equal group, group I served as negative controls, group II received normal saline as a vehicle, group III treated with ALA (50 mg/kg/day), group IV treated with SP (300 mg/kg/day), group V treated with manganese chloride (MnCl2) at dosage of 74 mg/ kg/five times/week, along with rats in groups VI (MnCl2/ALA), group VII (MnCl2/SP) and group VIII (MnCl2/ALA/SP). All treatments were administrated through oral route for eight-week, after that, the brain Mn, oxidant/ antioxidant stress and inflammatory biomarkers, as well as the histopathological and immunohistochemical changes of the brain tissues were examined. Our results revealed that MnCl2 induced an overwhelming neurotoxicity evident by the elevation of brain Mn, serum protein carbonyl, brain tumor necrosis factor- α with reduction in serum superoxide dismutase and brain interleukin-10. Histologically, Mn accumulation caused structural damage, intense brain caspase-3 immuno-expression and induction of heat shock protein-70. Administration of ALA and/or SP significantly decreased the brain levels of Mn, reduce the inflammatory response, re-established the cytotoxic changes and downregulated the caspase-3 immunoexpression of HSP-70. We can conclude that simultaneous ALA and/or SP administration elicited the most favorable protective effects against the Mn-induced neurotoxicity.

Keywords | Manganese, Spirulina platensis, Lipoic acid, Neurotoxicity, Caspase-3

Received | June 04, 2020; Accepted | July 15, 2020; Published | August 10, 2020

*Correspondence | Dr. Fatma Ibrahim, Faculty of Medicine, Department of Forensic Medicine and Clinical Toxicology, Zagazig University, Zagazig, Egypt, Zip code: 44519; Email: drfatmaibrahim88@gmail.com

Citation | Ibrahim F, Nomier MA, Shaheen MA, Sabik LME (2020). Evaluation of the effects of lipoic acid and *Spirulina platensis* on manganese-induced neurotoxicity in a rat model. Adv. Anim. Vet. Sci. 8(10): 1034-1044.

DOI | http://dx.doi.org/10.17582/journal.aavs/2020/8.10.1034.1044

ISSN (Online) | 2307-8316; ISSN (Print) | 2309-3331

Copyright © 2020 Ibrahim et al. This is an open access article distributed under the Creative Commons Attribution License, which permits unrestricted use, distribution, and reproduction in any medium, provided the original work is properly cited.

INTRODUCTION

Manganese (Mn) is a vital nutrient for human beings, animals and plants. It is essential for normal growth, well-being and present in each living cell. In the environment, Mn exists in food, water, soil and rocks (Santamaria and Sulsky, 2010). However, Mn has an imperative biological role, the brain Mn accumulation results in severe malfunctions in the central nervous system recognized as *manganism* (Bouabid et al., 2016). It is a major neurotoxic complication of heavy Mn exposure, characterized by neuronal cell death and incomplete functional recovery. In an industrial setting, unprotected exposure of steel workers to Mn fumes and/or dusts can

lead to fulminant neuropsychological sequences (Abbas et al., 2006). The basal ganglia is the main affected region, in particular the *globus pallidus* (de Moura et al., 2018).

Several theories have been postulated to explain the mechanism of Mn neurotoxicity (Erikson and Aschner, 2003). The most realistic assumption suggests that Mn has a predilection to accumulate within the brain mitochondria resulting in free radicals' formation and neural cell death (Chtourou et al., 2011). Biologically, the balance between oxidants' production and endogenous antioxidant defense mechanisms is warranted and any disruption for this balance results in oxidative stress damage (Tibullo et al., 2017).



Advances in Animal and Veterinary Sciences

Alpha lipoic acid (ALA) is a natural antioxidant, a sulfurcontaining compound and it served as a necessary cofactor for a plenty of enzyme complexes (Rochette et al., 2015). It plays a protective role in biological systems owing to its disulfhydryl groups (Shila et al., 2005). Alpha lipoic acid acts through different mechanisms; i) it can antagonize the body oxidative stress status by scavenging free radicals, ii) decreasing the lipid peroxidation, iii) preventing the DNA damage caused by reactive oxygen species (ROS) along with increasing intra-cellular antioxidants (Tibullo et al., 2017).

Spirulina platensis (SP) is a multicellular cyanobacteria, has a major contribution in the health sector, food industries and aquacultures (Soni et al., 2017). Recently, SP is one of the most considerable prophylactic dietary elements because of its nutrient profile, beneficial health effects and safety profile (Serban et al., 2016). It is considered as a main dietary compound, mainly in North Africans and Mexicans due to high micro and macronutrients, e.g., antioxidant molecules, β -carotene, phycocyanin, microelements, vitamins, amino acids and fatty acids (Ku et al., 2013).

In this context, we conducted this study to explore the protective effects of ALA and/or SP against MnCl2-induced brain damage.

MATERIALS AND METHODS

COMPOUNDS

Manganese (manganese chloride tetrahydrate) was obtained from Research-Lab Fine Chemicals Industries Co., India. *SP* was obtained from El-hellow Co., Egypt. ALA, as Neuropatex 600mg capsules was obtained from Atos Pharmaceutics Co., Egypt.

We dissolved MnCl2, *SP* powder and ALA in normal saline to be orally administered to the rats.

EXPERIMENTAL ANIMALS

We conducted this study using 64 adult male albino rats (150 to 200 gm for each). Before launching the experiment, all animals were subjected to two-week duration of adaption to establish their physical well-being and to dismiss any diseased animals. All rats received care in agreement with the "Research Ethics Committee", who approved the proposal of the experiment.

STUDY DESIGN

This study encompassed eight equal groups, with eight rats in each one.

Group I (negative control): rats received no medication; Group II (vehicle): rats were treated with normal saline (1 ml/day); Group III (ALA): rats were treated with ALA, at dose of 50 mg/kg daily according to Dwivedi et al. (2014); Group IV/SP: Rats were treated with SP, at dose of 300 mg/kg daily according to Simsek et al. (2009); Group V (MnCl2): Rats were treated with MnCl2, at dose of 74 mg/ kg, five times/week (Manganese Safety Data Sheet, 2012); Group VI (MnCl2/ALA): rats were treated with ALA and MnCl2; Group VII (MnCl2/SP): rats were treated with SP and MnCl2; Group VIII (MnCl2/ALA/SP): rats were treated with ALA, SP and MnCl2 for eight weeks.

The co-treated groups received MnCl2, ALA and SP at the same formerly stated doses.

All treatments were given orally for eight weeks.

SAMPLE COLLECTIONS BLOOD AND BRAIN TISSUE COLLECTION

At the end of treatment protocol, we collected blood samples from orbital vessels of the medial canthus in clean test tubes then separation of the serum was done by blood centrifugation at 664×g for 10 minutes. The supernatant sera were stored at -20°C until assayed for the measurement of superoxide dismutase (SOD) and protein carbonyl (PC). After that, all rats were scarified by dissection and the brains were weighed. Then the brains were divided into two parts. The first one underwent homogenization then stored at -80°C to measure Mn, tumor necrosis factor- α (TNF- α) and interleukin 10 (IL-10). The other part was prepared for histopathological and immunohistochemical studies.

BRAIN MN LEVEL

For digestion of the brain tissues, they were added to 5 ml of nitric/perchloric acids mixture. Then, the samples were exposed to heat at 70°C for 3 hours in a water bath, then cooling, filteration and dilution by addition of deionized water in order to analyze them (Zantopoulos et al., 1996). Manganese was measured by Buck scientific 210VGP Atomic Absorption Spectrophotometry at 279.5 nm wave-length.

OXIDANT/ANTIOXIDANT BIOMARKERS

Superoxide dismutase was analyzed colorimetrically in accordance with the method of Nishikmi et al. (1972) at a wave-length of 560 nm, directed by the company's guidelines (Biodiagnostic, CAT. No. SD 2521).

Cayman's protein carbonyl assay kit (Item No.10005020). The protein-hydrozone produced was measured by spectrophotometry at an absorbance between 360-385 nm. The carbonyl content could then be a standard for protein concentration.

INFLAMMATORY BIOMARKERS

Tumor necrosis factor- α activity and IL-10 level were

analyzed using ELISA kits (CUSABIO, CAT. No. CSB-E11987r and Mybiosource, CAT. No. MBS269138).

HISTOLOGICAL STUDY

LIGHT MICROSCOPY

The brain tissues were submerged in buffered formalin 10% then consistently processed, fixed in a soft paraffin wax at 55 °C for 2 hours and in a hard paraffin at 60 °C for 2 h, and divided to 5 μ m-thickness sections that were stained by hematoxylin and eosin (H and E) (Kiernan, 2015), then examined by light microscope.

IMMUNOHISTOCHEMISTRY

The brain sections were prepared for immune-histochemical staining then incubated at 4°C with a rabbit polyclonal anticaspase (caspase-3) primary antibody (Ab) (Ramos-Vara, 2005) or anti-heat shock protein 70 (HSP-70) primary Ab (Welch and Feramisco, 1985) in a phosphate-buffered saline (PBS). Afterwards, 3 thoroughgoing rinses with PBS, they were put in incubator with a IgG biotin-conjugated secondary Ab for 20 minutes at 32°C. Subsequently, the sections were counter-stained with hematoxylin.

HISTOMORPHOMETRIC ANALYSIS

Morphometric analysis of sections stained with H&E, caspase-3 and HSP-70 was done by Leica Qwin 500 Image Analyzer Computer System at Pathology Department, Faculty of Dentistry, Cairo University. Vacuolated cells (%) and total average intensity of caspase-3 and HSP-70 were assessed and measured in casually-chosen 5 fields/section in different sections from each group.

STATISTICAL ANALYSIS

The quantitative variables in different groups were stated as mean±standard deviation (SD), and were compared with each other by one-way analysis of variance (ANOVA) followed by least significant difference test (LSD). Differences were significant when the *P*-value (probability of chance) was <.05, while, $P \ge .05$ indicates a non-significant difference. All statistical comparisons were two-tailed. Vacuolated cells as percentages were assessed in H&E sections, while caspase-3 and HSP-70 were assessed as immune average signal intensity. IBM SPSS Statistics (version 24) were used for the statistical analysis.

RESULTS

BODY WEIGHT AND RELATIVE BRAIN WEIGHT

Throughout the experiment, low physical activity was remarkable in the MnCl2-treated group. Regarding the mortality rates, three rats expired in the MnCl2, MnCl2/ SP and MnCl2/ALA/SP groups (individual animal from every group of them), but they were not statistically significant. MnCl2-treated group exhibited a decreased

Advances in Animal and Veterinary Sciences final body weight compared to the control group. ALA

and/or SP caused an increased final body weight compared to MnCl2-treated group. On the other hand, the increased mean relative brain weight in MnCl2-treated group in comparison to other treated groups existed (P<.001 for each), as shown in Table 1.

 $Relaive braim weight = \frac{absolute \ brain \ weight \ (gm)}{body \ weight \ on \ the \ day \ of \ sacrifice \ (gm)} \times 100$ (Balijepalli et al., 2015).

BRAIN MN LEVEL

We found that MnCl2-treated group revealed significant increases of brain Mn levels. The co- treatment with ALA and/or SP, resulted in significant decreases of the brain Mn level, compared to MnCl2-treated rats, as presented in Table 2.

OXIDANT/ANTIOXIDANT BIOMARKERS

We observed very high statistically significant differences in MnCl2, MnCl2/ALA, MnCl2/SP and MnCl2/ALA/ SP groups in comparison to the control group (*P*<.05). We found significant increase in mean PC with significant decrease in mean SOD activity in MnCl2-treated group in comparison to MnCl2/ALA, MnCl2/SP and MnCl2/ ALA/SP treated groups, as presented in Table 2.

INFLAMMATORY BIOMARKERS

Very high statistically significant differences in MnCl2, MnCl2/ALA, MnCl2/SP and MnCl2/ALA/SP groups in comparison to control group were existed (*P*<.001).

There were significant increases in mean TNF- α and significant decreases in mean IL-10 levels in MnCl2-treated group in comparison to MnCl2/ALA, MnCl2/SP and MnCl2/ALA/SP treated groups, as presented in Table 2.

HISTOLOGICAL STUDY LIGHT MICROSCOPY

Histopathological examination of H and E-stained sections of the cerebral cortex from control group, ALA and SP treated-rats exhibited the normal histological architecture of the brain cortex. The most prominent cells in these layers were the pyramidal and granular cells along with their supporting neuroglia. The pink stained neuropils were crowded with neuronal and glial cell processes with blood vessels (Table 3, Figures 1 and 2; control).

Examination of MnCl2-treated group sections displayed marked histological abnormalities in all of the cortex's layers with many variable sized-vacuoles between and inside most of the cells. Most of the pyramidal and granular cells were shrunken with had pkynotic nuclei and loss of their processes. The neuropils surrounding the nerve cells and neuroglia exhibited marked vacuolations (Table 3,

Table 1: Effects of MnCl2, ALA, SP and their combination on body weight and relative brain weight after 8 weeks of treatment.

| Variables | Control | Vehicle | ALA | SP | MnCl2* | MnCl2/ALA | MnCl2/SP* | MnCl2/ALA/SP* |
|-----------------------------|-------------|------------|------------|------------------|---------------------------|----------------------------|----------------------------|------------------------------------|
| Initial body weight (gm) | 183.6±5.7 | 185.1±6.7 | 184.9±4.5 | 181.6±3.2 | 183.0±4.9 | 184.8±6.1 | 186.1±5.4 | 182.9 ±3.1 |
| 0.0 | 261.4±5.3 | 253.2±7.6 | 257.5±4.7 | 255.7±7.8 | 184.4±6.0 ^{abcd} | 228.4±5.9 ^{abcde} | 224.6±4.6 ^{abcde} | $240.1 \pm 3.6^{\mathrm{abcdefg}}$ |
| weight (gm) | | | | | | | | |
| Relative brain | 0.057+0.041 | 0 56+0 065 | 0 58+0 035 | 0.57 ± 0.037 | 0 80+0 038abcd | $0.66+0.038^{abcde}$ | 0 67+0 033abcde | 0 62+0 029abcdefg |

Relative brain 0.57 ± 0.041 0.56 ± 0.065 0.58 ± 0.035 0.57 ± 0.037 0.80 ± 0.038^{abcd} 0.66 ± 0.038^{abcde} 0.67 ± 0.033^{abcde} $0.62\pm0.029ab^{cdetg}$ weight (gm)

Eight rats per group, except* seven rats. MnCl2: Manganese chloride; ALA: Alpha lipoic acid; SP: Spirulina. Data are stated as mean±SD; *P*value <0.05 is significant; LSD following ANOVA expressed as letters: ^a: significant *versus* control; ^b: significant *versus* vehicle; ^c: significant *versus* ALA; ^d: significant *versus* SP; ^c: significant *versus* Mn; ^f: significant *versus* Mn/ALA; ^g: significant *versus* Mn/SP.

Table 2: Effects of MnCl2, ALA, SP and their combination on laboratory findings after 8 weeks of treatment.

| Variables | Control | Vehicle | ALA | SP | MnCl2* | MnCl2/ALA | MnCl2/SP* | MnCl2/ALA/SP* |
|---------------------|-------------|-------------|-------------|-------------|----------------------------|-------------------------------|----------------------------------|--------------------------------------|
| Brain Mn (mg/dL) | 0.036±0.011 | 0.032±0.012 | 0.033±0.010 | 0.036±0.019 | 0.43±0.017 ^{abcd} | $0.20\pm0.011^{\text{abcde}}$ | 0.25 ± 0.017^{abcdef} | $0.097{\pm}0.020^{\rm abcdefg}$ |
| SOD (U/L) | 0.286±0.006 | 0.285±0.006 | 0.282±0.007 | 0.289±0.007 | 0.154 ± 0.007^{abcd} | 0.215 ± 0.007^{abcde} | 0.241 ± 0.037^{abcdef} | $0.268 \pm 0.007^{\mathrm{abcdefg}}$ |
| PC (nmol/ mL) | 0.124±0.003 | 0.125±0.003 | 0.123±0.005 | 0.126±0.004 | 0.240 ± 0.013^{abcd} | 0.181 ± 0.006^{abcde} | 0.169 ± 0.004^{abcdef} | $0.157{\pm}0.005^{\rm abcdefg}$ |
| TNF-α (pg/mg) | 0.139±0.026 | 0.158±0.017 | 0.148±0.035 | 0.140±0.014 | 0.343 ± 0.030^{abcd} | 0.211 ± 0.012^{abcde} | $0.199 \pm 0.010^{\text{abcde}}$ | $0.163 \pm 0.008^{abcdefg}$ |
| IL-10 (pg/mg) | 0.268±0.004 | 0.266±0.004 | 0.265±0.003 | 0.269±0.004 | 0.140 ± 0.055^{abcd} | $0.209{\pm}0.007^{\rm abcde}$ | 0.225 ± 0.007^{abcde} | $0.236 \pm 0.005^{\mathrm{abcdef}}$ |

Eight rats per group, except* seven rats. MnCl2: Manganese chloride; ALA: Alpha lipoic acid; SP: Spirulina. Data are stated as mean±SD; *P*value <0.05 is significant; LSD following ANOVA expressed as letters: ^a: significant *versus* control; ^b: significant *versus* vehicle; ^c: significant *versus* ALA; ^d: significant *versus* SP; ^e: significant *versus* Mn, ^f: significant *versus* Mn/ALA; ^g: significant *versus* Mn/SP; SOD: Superoxide dismutase; PC: Protein carbonyl; TNF-α: Tumor necrosis factor-α; IL-10: Interleukin 10.

Table 3: Effects of MnCl2, ALA, SP and their combination on the histopathological findings after 8 weeks of treatment.

| Variables | Control | MnCl2* | MnCl2/ALA | MnCl2/SP* | MnCl2/ALA/SP* |
|-------------------------------------|----------|--------------------|---------------------------|--------------------|-----------------------------|
| Vacuolated cells (%) | 0.0±0.0 | 92.3±12.9ª | 16.5±3.3 ^{ab} | 16.1 ± 3.0^{ab} | $5.0\pm1.4^{\mathrm{abcd}}$ |
| Caspase-3 (Total average intensity) | 4.8±0.3 | 82.6±1.4ª | $7.9\pm0.8^{\mathrm{ab}}$ | 8.0 ± 0.3^{ab} | 5.8 ± 0.5^{bcd} |
| HSP70 (Total average intensity) | 11.5±0.5 | 48.9 ± 1.7^{a} | 12.5±0.4 ^b | 11.6 ± 0.4^{b} | 8.5±0.3 ^b |

Eight rats per group, except* seven rats. MnCl2: Manganese chloride; ALA: Alpha lipoic acid; SP: Spirulina. Data are stated as mean±SD; *P*value <0.05 is significant; LSD following ANOVA expressed as letters: ^a: significant *versus* control; ^b: significant *versus* MnCl2; ^c: significant *versus* MnCl2/ALA; ^d: significant *versus* MnCl2/SP.

Figures 1 and 2; MnCl2). Examination of sections of MnCl2-treated rats concomitantly with ALA and/or SP for timescale revealed improved nerve cells and neuroglial cells in various areas. Most of pyramidal and granular cells were more or less comparable to that of the controls. Some of the neuroglia were almost as controls, whereas scarce cells were more darkly stained and the neuropils were still vacuolated. Few pyramidal cells were less affected in between the normal granular cells (Table 3, Figures 1 and 2: MnCl2/ALA, MnCl2/SP and MnCl2/ALA/SP).

IMMUNOHISTOCHEMISTRY

Immunohistochemical analysis for the detection of caspase-3 and HSP-70 in brain tissue showed intense expression of

casapse-3 and HSP-70 in MnCl2 treated rats compared with other groups. Evident improvement was acquired by the use of ALA and/or SP (Table 3, Figures 3 and 4).

HISTOMORPHOMETRICAL STATISTICAL RESULTS

We observed a significant increased percentage of the vacuolated cells with dark nuclei in MnCl2-treated group compared to control, MnCl2/ALA, MnCl2/SP and MnCl2/ALA/SP treated groups (*P*<0.05), (Table 3).

Similarly, a significant increase in the number of capsase-3 positive cells in MnCl2-treated group in comparison to control, MnCl2/ALA, MnCl2/SP and MnCl2/ALA/SP treated groups (*P*<0.05), (Table 3). Overexpression of



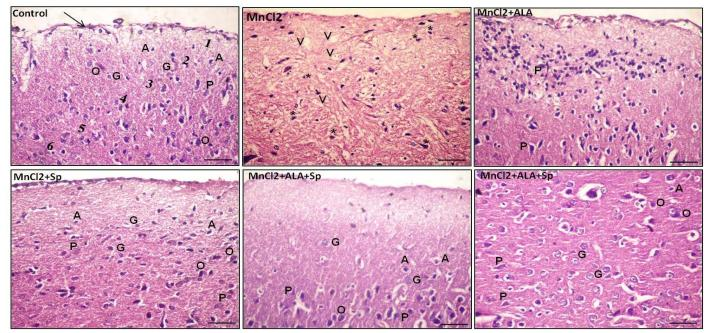

Figure 1: Photomicrograph of the rat cerebral cortex in different experimental groups. Control group consisting of pia matter (arrow), molecular layer (1), outer granular layer (2), outer pyramidal layer (3), inner granular layer (4), inner pyramidal layer (5) and multiform layer (6). MnCl2-treated group showing vaculation (V) in the neuropil. Most of the neurons and neuroglial cells had pkynotic nuclei (*) and lost their processes. The use of ALA and/or Spirulina along with MnCl2 revealed improvement in nerve cells in many areas. Pyramidal cells (P), Granular cells (G), Oligodendrocytes (O), Astrocytes (A), (Scale bar=50µm, H and E stain).

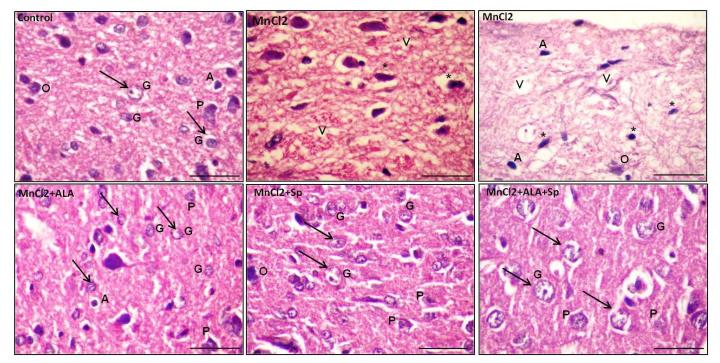

Figure 2: Photomicrograph of the rat cerebral cortex in different experimental groups. Control group with bright and vesicular nuclei (arrow) at the neuronal and neuroglial level. The neuropil is densly packed. MnCl2-treated rats presented massive vaculations (V) in the neuropil with widespread neuronal and neuroglial loss with pkynotic nuclei (*). The use of ALA and/or Spirulina along with MnCl2 showed marked enhancement in the neuropil in many areas with bright vesicular nuclei (arrow). Pyramidal cells (P) and granular cells (G), Oligodendrocytes (O), Astrocytes (A), (scale bar=20µm. H and E stain)



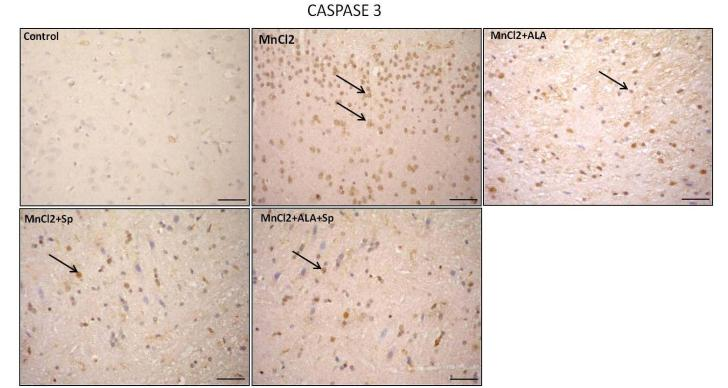

Figure 3: Photomicrograph of caspase-3 immunohistochemistry in the cerebral cortex showing intense expression of caspase-3 in MnCl2 treated rats compared to other groups. Marked improvement was acquired by the use of ALA and/ or SP. Arrow indicates caspase-3 positive cells (stained brown) (Scale bar=50µm).



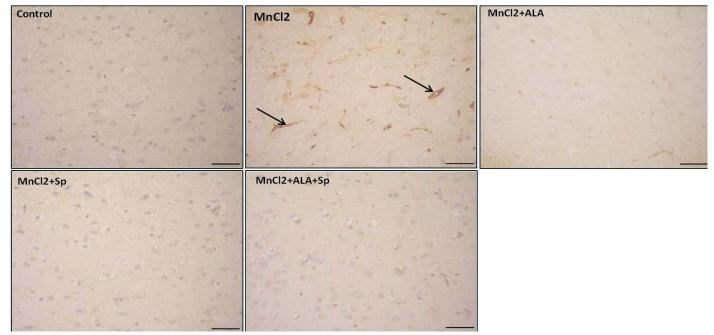

Figure 4: Photomicrograph of HSP-70 immunohistochemistry in the cerebral cortex showing increased expression of HSP-70 in MnCl2 treated rats compared to other groups. Marked improvement was acquired by the use of ALA and/ or SP. Arrow indicates HSP-70 positive cells (stained brown) (Scale bar=50µm).

HSP70 in MnCl2 treated rats compared with other groups. The use of ALA and/or Sp caused marked improvement (P<0.05), (Table 3).

DISCUSSION

Manganese is an environmental pollutant. It is

October 2020 | Volume 8 | Issue 10 | Page 1039

Advances in Animal and Veterinary Sciences

incriminated as risk factor for Parkinson's disease as well as other neurodegenerative conditions (Martinez-Finley et al., 2012).

Our study revealed that brain Mn levels were elevated with induced inflammatory and oxidative stress damage in the brain cells along with histopathological and immunohistochemical impairments. We proved that ALA and/or SP had ameliorative effects via antioxidant, antiinflammatory and anti-apoptotic mechanisms, as well as almost restoration of brain histopathological damage caused by MnCl2. However, the most favorable protective effects against the MnCl2-induced neurotoxicity were evident with simultaneous ALA and SP administration.

Accumulation of Mn in brain is associated with a relatively long half-life and a sluggish elimination rate (Morello et al., 2008). Based on this fact, our finding showed that brain Mn levels were markedly elevated in MnCl2-treated rats. Likewise, O'Neal et al. (2014).

In our study, MnCl2 poisoning caused a significant decline in SOD activity and a significant rise in PC levels. Superoxide dismutase is a critical antioxidant in the mammalians. It has a vital role in preserving the basic cellular physiology (Fridovich, 1997; Waddington et al., 2000; Buettner et al., 2006).

Moreover, the significant low SOD activity in MnCl2treated group could be accredited to brain mitochondrial accumulation of Mn that hinders the oxidative phosphorylation and encourages free radicals' generation. In addition, oxidative stress can stimulate cellular membranes' radical-mediated injury, with resultant lipid peroxidation (Deavall et al., 2012).

Oxidation of protein side chains released carbonyl groups, in particular aldehydes and ketones (Dalle-Donne et al., 2003). The carbonyl dominance in the tissues is a reflection of Mn ability to overproduce reactive free radicals overwhelming the antioxidant system capacity (Liu et al., 2013).

Our findings established that MnCl2 exposure for eight weeks was associated with significant upregulation of brain TNF- α levels with significant downregulation of IL-10. Adipocytes and the peripheral tissues are the key producers of TNF- α as well as they augment tissue-specific inflammatory cascades mediated by ROS and activation of different transcriptional pathways (Akash et al., 2018).

In corroboration, Nadeem et al. (2018) and Nkpaa et al. (2019), clarified the inflammatory signaling of Mn induced neurotoxicity. Furthermore, Mn stimulates lipopolysaccharide-induced microglial cytokines production October 2020 | Volume 8 | Issue 10 | Page 1040 such as TNF- α (Filipov et al., 2005; Liu et al., 2009).

Interleukin-10 is a potent anti-inflammatory cytokine that is expressed by innate/adaptive immune cells and the injurious agent. It acts by inhibition of the immune reaction of macrophages and monocytes (Moore et al., 2001; Mosser, 2003; Saraiva and O'Garra, 2010). In this vein, Song and Coworkers (2016), stated that exposure to Mn led to downregulation of IL-10 levels.

Histopathological findings in this study coincide with Chtourou et al. (2010); Adedara et al. (2017). These findings are linked to oxidative damage in the brain with subsequent reduction in antioxidant defenses with accumulation of ROS following prolonged Mn exposure.

Immunohistochemical examination of brain sections of all MnCl2-treated rats in the current work showed many neurons with strong positive reactions to the caspase-3 antibodies in their cytoplasm. These findings agree with Nadeem et al. (2018), who found that Mn caused increased caspase-3 expression to about 11-fold as in comparison to the controls.

Intense positive reaction to caspase-3 in the present work could be accredited to the exaggerated oxidative stress that triggered instabilities in the permeability of mitochondrial membranes and free radicals escape of from the mitochondria to the cytosol, which attach to apoptotic protease activating factor 1 (Apaf-1), and trigger the caspase cascade, resulting in cell death (Liu et al., 2005).

Our results disclosed that MnCl2 elicited strong positive HSP-70 reaction. These findings coincide with preceding researches, which stated that Mn exposure modifies the HSPs expression in different species. Many evidences refer to increased HSP-70 levels after Mn exposure, as a trial for protection from the toxic and oxidative stress effects elicited by Mn (Zhang et al., 2002; Zhu et al., 2013; Nicosia et al., 2015). Positive staining for HSP-70 in the brain tissue mirrored the oxidant overhelming and the exhaustion of the antioxidant enzymes (Kalmar and Greensmith, 2009).

"Antioxidants" term could be applied to minerals, vitamins or amino acids. Antioxidants may act separately or collaborate defending each other on exposure to oxidative stress. Furthermore, every single antioxidant is extremely definite for one or two free radicals (Tibullo et al., 2017).

Alpha lipoic acid or its reduced active form, Dihydrolipoic acid (DHLA) have a multitude of biochemical-biological functions like regeneration endogenous antioxidants for example, ascorbic acid vitamin E (Rochette et al., 2013). In addition, ALA and DHLA act as direct ROS scavengers,

and could bind redox-active metal complexes, as free iron, copper and Mn (Holmquist et al., 2007; Goraçca et al., 2011).

In our study, co-administration of ALA resulted in decreased brain Mn, PC and TNF- α , besides increased SOD activity and IL-10 levels. Moreover, ALA improved the histopathological and immunohistochemical changes induced by MnCl2.

Our results agree with the previous study of Luo et al. (2017), which stated that ALA increased the body weight gain when co-administrated with toxic metals (Luo et al., 2017). According to Moini et al. (2002), ALA acts as an insulin sensitizer that improves insulin sensitivity and hastens the recovery of pancreatic β -cells improving the glucose uptake.

Thiols provide safeguard against lipid peroxidation in biological systems (Stankiewicz et al., 2002). Alpha lipoic acid, a dithiol, scavenges the free radicals as well as chelates the free iron involved in these radicals formation (Packer et al., 1997). Additionally, ALA and DHLA can cross freely the blood brain barrier and cell membranes, promoting the activation of other antioxidants molecules as coenzyme Q10 (Mihai et al., 2010).

Alpha lipoic acid supplementation decreased the inflammatory TNF- α and increased anti-inflammatory IL-10 levels according to Zembron-Lacny et al. (2013). Besides, the capability of ALA to inhibit the inflammatory mediators is based on nuclear factor-kappa B activation (Tanaka et al., 2015).

In this study, SP antagonized the MnCl2-induced neurotoxicity; as indicated by decreased brain Mn, PC and TNF- α , as well as increased SOD and IL-10. Additionally, SP reversed the histopathological and immunohistochemical changes induced by MnCl2.

Concerning the body weight, our results agree with other studies which confirmed that co-treatment with SP significantly increased the body weight as compared to rats exposed to toxic agent only (Ponce-Canchihuaman et al., 2010; Gaurav et al., 2011).

The gastrointestinal tract, the first contact site of the body to various xenobiotics administered orally, is rich in cytokines, growth factors and humoral mediators that control the activity of the liver, the pancreas and the GITbrain neurohumoral axis. In this context, the oral route of SP administration had great benefits to overcome Mn poisoning (Strader and Woods, 2005).

According to Gelagutashvili et al. (2003); Bashandy et al. (2016); Khalil et al. (2018); SP can act as metal chelator

October 2020 | Volume 8 | Issue 10 | Page 1041

that can eliminate Mn from the body. The protective role of SP could be accredited to its unique composition of antioxidants, such as C-phycocyanin, carotenes, microelements, amino acids, fatty acids and carbohydrates which have influential antioxidant and anti-inflammatory properties (Abdelkhalek et al., 2015).

In our study, SP showed better protective effect than ALA. However, the combined supplementation effectively caused marked improvement superior to the solitary use of each. That is most likely because of the combined antioxidant, anti-inflammatory effects, along with neuroprotection of both.

CONCLUSION

We found that MnCl2 exposure induced evident damage in brain tissue in rats, as determined by biochemical and histological alterations. The administration of ALA and/or SP protected against MnCl2-induced neurotoxic effects. The most desirable protective effect against the MnCl2induced neurotoxicity was achieved in combined ALA and SP supplementation.

ACKNOWLEDGEMENT

The author would like to thank Rofaida Ashraf Afifi (British medical student) for her great help with the manuscript English language editing.

AUTHORS CONTRIBUTION

Mahmoud A. Nomier and Laila M.E. Sabik planned this study and revised the manuscript. Fatma Ibrahim performed the experimental work, samples collection and all laboratory tests. Mohamed A. Shaheen performed the histological studies. All authors shared manuscript writing.

CONFLICT OF INTEREST

The authors have declared no conflict of interest.

REFERENCES

- •Abbas AR, Sabik LME, Kamel A, Shawky KM (2006). Neurotoxicity of manganese among steel workers: A comparative cross sectional study. Egypt. J. Forensic Sci. Appl. Toxicol. 6: 85-106.
- Abdelkhalek NK, Ghazy EW, Abdel-Daim MM (2015). Pharmacodynamic interaction of Spirulina platensis and deltamethrin in freshwater fish Nile tilapia, Oreochromis niloticus: impact on lipid peroxidation and oxidative stress. Environ. Sci. Pollut. Res., 22: 3023-3031. https://doi. org/10.1007/s11356-014-3578-0
- •Adedara IA, Subair TI, Ego VC, Oyediran O, Farombi EO (2017). Chemoprotective role of quercetin in manganese-



Advances in Animal and Veterinary Sciences

Advances in Animal and Veterinary Sciences

OPEN OACCESS

induced toxicity along the brain-pituitary-testicular axis in rats. Chem. Boil. Interact. 263: 88-98. https://doi. org/10.1016/j.cbi.2016.12.019

- Akash MSH, Rehman K, Liaqat A (2018). Tumor necrosis factor-alpha: role in development of insulin resistance and pathogenesis of type 2 diabetes mellitus. J. Cell. Biochem. 119: 105-110. https://doi.org/10.1002/jcb.26174
- Balijepalli MK, Suppaiah V, Chin A-m, Buru AS, Sagineedu SR, Pichika MR (2015). Acute oral toxicity studies of Swietenia macrophylla seeds in Sprague Dawley rats. Pharmacogn. Res. 7: 38. https://doi.org/10.4103/0974-8490.147197
- Bashandy SA, El Awdan SA, Ebaid H, Alhazza IM (2016). Antioxidant potential of Spirulina platensis mitigates oxidative stress and reprotoxicity induced by sodium arsenite in male rats. Oxidat. Med. Cell. Longevity. 2016: 1-8. https://doi.org/10.1155/2016/7174351
- Bouabid S, Tinakoua A, Lakhdar-Ghazal N, Benazzouz A (2016). Manganese neurotoxicity: behavioral disorders associated with dysfunctions in the basal ganglia and neurochemical transmission. J. Neurochem. 136: 677-691. https://doi.org/10.1111/jnc.13442
- •Buettner GR, Ng CF, Wang M, Rodgers V, Schafer FQ (2006). A new paradigm: manganese superoxide dismutase influences the production of H2O2 in cells and thereby their biological state. Free Radic. Biol. Med. 41: 1338-1350. https://doi.org/10.1016/j.freeradbiomed.2006.07.015
- Chtourou Y, Fetoui H, Sefi M, Trabelsi K, Barkallah M, Boudawara T, Zeghal N (2010). Silymarin, a natural antioxidant, protects cerebral cortex against manganeseinduced neurotoxicity in adult rats. Biometals. 23:.985-996. https://doi.org/10.1007/s10534-010-9345-x
- Chtourou Y, Trabelsi K, Fetoui H, Mkannez G, Kallel H, Zeghal N (2011). Manganese induces oxidative stress, redox state unbalance and disrupts membrane bound ATPases on murine neuroblastoma cells in vitro: protective role of silymarin. Neurochem. Res. 36: 1546-1557. https://doi. org/10.1007/s11064-011-0483-5
- Dalle-Donne I, Rossi R, Giustarini D, Milzani A, Colombo R (2003). Protein carbonyl groups as biomarkers of oxidative stress. Clin. Chim. Acta. 329: 23-38. https://doi. org/10.1016/S0009-8981(03)00003-2
- de Moura TC, Afadlal S, Hazell AS (2018). Potential for stem cell treatment in manganism. Neurochem. Int. 112: 134-145. https://doi.org/10.1016/j.neuint.2017.10.005
- Deavall DG, Martin EA, Horner JM, Roberts R (2012). Druginduced oxidative stress and toxicity. J. Toxicol. 2012. https:// doi.org/10.1155/2012/645460
- Dwivedi N, Flora G, Kushwaha P, Flora SJ (2014). Alpha-lipoic acid protects oxidative stress, changes in cholinergic system and tissue histopathology during co-exposure to arsenicdichlorvos in rats. Environ. Toxicol. Pharmacol. 37: 7-23. https://doi.org/10.1016/j.etap.2013.10.010
- Erikson KM, Aschner M (2003). Manganese neurotoxicity and glutamate-GABA interaction. Neurochem. Int. 43: 475-480. https://doi.org/10.1016/S0197-0186(03)00037-8
- Filipov NM, Seegal RF, Lawrence DA (2005). Manganese potentiates in vitro production of proinflammatory cytokines and nitric oxide by microglia through a nuclear factor kappa B–dependent mechanism. Toxicol. Sci. 84: 139-148. https:// doi.org/10.1093/toxsci/kfi055
- Fridovich I (1997). Superoxide anion radical (O· 2), superoxide dismutases, and related matters. J. Biol. Chem. 272: 18515-18517. https://doi.org/10.1074/jbc.272.30.18515

- •Gaurav D, Preet S, Dua K (2011). Prevention of cadmium bioaccumulation by herbal adaptogen: Spirulina platensis. J. Chem. Pharm. Res., 5: 603-608.
- Gelagutashvili E, Belokobyl'skiĭ A, Rcheulishvili A, Mosulishvili L (2003). Interaction of Pb (II) ions with C-phycocyanin from Spirulina platensis: effect of ionic strength. Biofizika. 48: 589-594.
- Gorąca A, Huk-Kolega H, Piechota A, Kleniewska P, Ciejka E, Skibska B (2011). Lipoic acid-biological activity and therapeutic potential. Pharmacol. Rep., 63: 849-858. https://doi.org/10.1016/S1734-1140(11)70600-4
- Holmquist L, Stuchbury G, Berbaum K, Muscat S, Young S, Hager K, Münch G (2007). Lipoic acid as a novel treatment for Alzheimer's disease and related dementias. Pharmacol. Ther. 113: 154-164. https://doi. org/10.1016/j.pharmthera.2006.07.001
- Kalmar B, Greensmith L (2009). Induction of heat shock proteins for protection against oxidative stress. Adv. Drug Delivery Rev. 61: 310-318. https://doi.org/10.1016/j. addr.2009.02.003
- Khalil SR, Khalifa HA, Abdel-Motal SM, Mohammed HH, Elewa YH, Mahmoud HA (2018). Spirulina platensis attenuates the associated neurobehavioral and inflammatory response impairments in rats exposed to lead acetate. Ecotoxicol. Environ. Saf. 157: 255-265. https://doi. org/10.1016/j.ecoenv.2018.03.068
- •Kiernan JA (2015). Histological and histochemical methods: theory and practice [Chapter 5]." (2015): 72-136.
- Ku CS, Yang Y, Park Y, Lee J (2013). Health benefits of blue-green algae: prevention of cardiovascular disease and nonalcoholic fatty liver disease. J. Med. Food. 16: 103-111. https://doi.org/10.1089/jmf.2012.2468
- Liu M, Cai T, Zhao F, Zheng G, Wang Q, Chen Y, Chen J (2009). Effect of microglia activation on dopaminergic neuronal injury induced by manganese, and its possible mechanism. Neurotoxicity Res. 16: 42-49. https://doi. org/10.1007/s12640-009-9045-x
- Liu M-Y, Cheng Y-J, Chen C-K, Yang B-C (2005). Coexposure of lead-and lipopolysaccharide-induced liver injury in rats: involvement of nitric oxide-initiated oxidative stress and TNF-α Shock. 23: 360-364. https://doi.org/10.1097/01. shk.0000158116.77328.1d
- Liu X-f, Li Z-p, Tie F, Liu N, Zhang Z-w, Xu S-w (2013). Effects of manganese-toxicity on immune-related organs of cocks. Chemosphere. 90: 2085-2100. https://doi. org/10.1016/j.chemosphere.2012.10.072
- Luo T, Liu G, Long M, Yang J, Song R, Wang Y (2017). Treatment of cadmium-induced renal oxidative damage in rats by administration of alpha-lipoic acid. Environ. Sci. Pollut. Res. 24: 1832-1844. https://doi.org/10.1007/ s11356-016-7953-x
- Martinez-Finley EJ, Chakraborty S, Fretham SJ, Aschner M (2012). Cellular transport and homeostasis of essential and nonessential metals. Metallomics. 4: 593-605. https://doi. org/10.1039/c2mt00185c
- Material Safety Data Sheet for Manganese chloride tetrahydrate

 Spectrum Chemical (2012). Available at: Https: //www.spectrumchemical.com/MSDS/M3350.pdf
- Mihai B, Lăcătuşu C, Graur M, Cijevschi-Prelipcean C, Mihai C (2010). Pharmacologic therapy in peripheral diabetic polyneuropathy Revista medico-chirurgicala a Societatii de Medici si Naturalisti din Iasi. 114: 332-341.
- •Moini H, Tirosh O, Park YC, Cho K-J, Packer L (2002).



 $R\text{-}\alpha\text{-lipoic}$ acid action on cell redox status, the insulin receptor, and glucose uptake in 3T3-L1 adipocytes. Arch. Biochem. Biophys. 397: 384-391. https://doi.org/10.1006/ abbi.2001.2680

- Moore KW, de Waal Malefyt R, Coffman RL, O'Garra A (2001). Interleukin-10 and the interleukin-10 receptor. Annu. Rev. Immunol. 19: 683-765. https://doi.org/10.1146/ annurev.immunol.19.1.683
- Morello M, Canini A, Mattioli P, Sorge R, Alimonti A, Bocca B, Sancesario G (2008). Sub-cellular localization of manganese in the basal ganglia of normal and manganese-treated rats: An electron spectroscopy imaging and electron energy-loss spectroscopy study. Neurotoxicology. 29: 60-72. https://doi. org/10.1016/j.neuro.2007.09.001
- Mosser DM (2003). The many faces of macrophage activation. J. leukocyte Boil. 73: 209-212. https://doi. org/10.1189/jlb.0602325
- Nadeem RI, Ahmed HI, El-Sayeh BM (2018). Protective effect of vinpocetine against neurotoxicity of manganese in adult male rats. Naunyn-Schmiedeberg's Arch. Pharmacol. 391: 729-742. https://doi.org/10.1007/s00210-018-1498-0
- Nicosia A, Salamone M, Mazzola S, Cuttitta A (2015). Transcriptional and biochemical effects of cadmium and manganese on the defense system of Octopus vulgaris paralarvae. BioMed. Res. Int. 2015, Article ID 437328, 11 pages. https://doi.org/10.1155/2015/437328
- Nishikimi M, Roa N, Yogi K (1972). Determination of superoxide dismutase in tissue homogenate. Biochem. Bioph. Res. Common. 46:.849-854. https://doi.org/10.1016/ S0006-291X(72)80218-3
- Nkpaa KW, Adedara IA, Amadi BA, Wegwu MO, Farombi EO (2019). Ethanol via regulation of NF-κB/p53 signaling pathway increases manganese-induced inflammation and apoptosis in hypothalamus of rats. Biol. Trace Elem. Res. 190: 101-108. https://doi.org/10.1007/s12011-018-1535-3
- O'Neal SL, Hong L, Fu S, Jiang W, Jones A, Nie LH, Zheng W (2014). Manganese accumulation in bone following chronic exposure in rats: Steady-state concentration and half-life in bone. Toxicol. Lett. 229: 93-100. https://doi.org/10.1016/j. toxlet.2014.06.019
- Packer L, Tritschler HJ, Wessel K (1997). Neuroprotection by the metabolic antioxidant α-lipoic acid. Free Radic. Biolo. Med. 22: 359-378. https://doi.org/10.1016/S0891-5849(96)00269-9
- Ponce-Canchihuamán JC, Pérez-Méndez O, Hernández-Muñoz R, Torres-Durán PV, Juárez-Oropeza MA (2010). Protective effects of Spirulina maxima on hyperlipidemia and oxidative-stress induced by lead acetate in the liver and kidney. Lipids Health Dis. 9: 35. https://doi. org/10.1186/1476-511X-9-35
- Ramos-VaraJ(2005).Technicalaspectsofimmunohistochemistry. Vet. Pathol. 42: 05-426. https://doi.org/10.1354/vp.42-4-405
- Rochette L, Ghibu S, Muresan A, Vergely C (2015). Alphalipoic acid: molecular mechanisms and therapeutic potential in diabetes. Can. J. Physiol. Pharmacol. 93(12): 1021-1027. https://doi.org/10.1139/cjpp-2014-0353
- Rochette L, Ghibu S, Richard C, Zeller M, Cottin Y, Vergely C (2013). Direct and indirect antioxidant properties of αlipoic acid and therapeutic potential. Mol. Nutr. Food Res. 57: 114-125. https://doi.org/10.1002/mnfr.201200608
- Santamaria AB, Sulsky SI (2010). Risk assessment of an essential element: manganese. J. Toxicol. Environ. Health, Part A. 73:

Advances in Animal and Veterinary Sciences

128-155. https://doi.org/10.1080/15287390903337118

- Saraiva M, O'garra A (2010). The regulation of IL-10 production by immune cells. Nat. Rev. Immunol. 10: 170-181. https:// doi.org/10.1038/nri2711
- Serban M-C, Sahebkar A, Dragan S, Stoichescu-Hogea G, Ursoniu S, Andrica F, Banach M (2016). A systematic review and meta-analysis of the impact of Spirulina supplementation on plasma lipid concentrations. Clin. Nutr. 35: 842-851. https://doi.org/10.1016/j.clnu.2015.09.007
- Shila S, Subathra M, Devi MA, Panneerselvam C (2005). Arsenic intoxication-induced reduction of glutathione level and of the activity of related enzymes in rat brain regions: reversal by dl-α-lipoic acid. Arch. Toxicol. 79: 140-146. https://doi.org/10.1007/s00204-004-0614-8
- Simsek N, Karadeniz A, Kalkan Y, Keles ON, Unal B (2009). Spirulina platensis feeding inhibited the anemia-and leucopenia-induced lead and cadmium in rats. J. Hazard. Mater. 164: 1304-1309. https://doi.org/10.1016/j. jhazmat.2008.09.041
- Song M, Liu T, Shi C, Zhang X, Chen X (2016). Bioconjugated manganese dioxide nanoparticles enhance chemotherapy response by priming tumor-associated macrophages toward M1-like phenotype and attenuating tumor hypoxia. ACS Nano. 10: 633-647. https://doi.org/10.1021/ acsnano.5b06779
- Soni RA, Sudhakar K, Rana R (2017). Spirulina–From growth to nutritional product: A review. Trends Food Sci. Technol. 69: 157-171. https://doi.org/10.1016/j.tifs.2017.09.010
- Stankiewicz A, Skrzydlewska E, Makiela M (2002). Effects of amifostine on liver oxidative stress caused by cyclophosphamide administration to rats. Drug Metabol. Drug Interact. 19(2): 67-82. https://doi.org/10.1515/ DMDI.2002.19.2.67
- Strader AD, Woods SC (2005). Gastrointestinal hormones and food intake. Gastroenterology. 128: 175-191. https://doi. org/10.1053/j.gastro.2004.10.043
- Tanaka Y, Kaibori M, Miki H, Nakatake R, Tokuhara K, Nishizawa M, Kwon AH (2015). Alpha-lipoic acid exerts a liver-protective effect in acute liver injury rats. J. Surg. Res. 193: 675-683. https://doi.org/10.1016/j.jss.2014.08.057
- Tibullo, D, Volti GL, Giallongo C, Grasso S, Tomassoni D, Anfuso CD, Bramanti V (2017). Biochemical and clinical relevance of alpha lipoic acid: antioxidant and anti-inflammatory activity, molecular pathways and therapeutic potential. Inflamm. Res. 66: 947-959. https://doi.org/10.1007/s00011-017-1079-6
- Waddington RJ, Moseley R, Embery G (2000). Periodontal Disease Mechanisms: Reactive oxygen species: a potential role in the pathogenesis of periodontal diseases. Oral Dis. 6: 138-151. https://doi.org/10.1111/j.1601-0825.2000. tb00325.x
- Welch WJ, Feramisco JR (1985). Rapid purification of mammalian 70,000-dalton stress proteins: affinity of the proteins for nucleotides. Mol. Cell. Biol. 5: 1229-1237. https://doi.org/10.1128/MCB.5.6.1229
- •Zantopoulos N, Antoniou V, Petsaga V, Zdragas A (1996). Copper concentrations in sheep liver and kidney in Greece. Vet. Hum. Toxicol. 38: 184-185.
- Zembron-Lacny A, Gajewski M, Naczk M, Dziewiecka H, Siatkowski I (2013). Physical activity and alpha-lipoic acid modulate inflammatory response through changes in thiol redox status. J. Physiol. Biochem. 69: 397-404. https://doi. org/10.1007/s13105-012-0221-8

•Zhang B-Y, Chen S, Ye F-L, Zhu C-C, Zhang H-X, Wang R-B, Zhang G-G (2002). Effect of manganese on heat stress protein synthesis of new-born rats. World J. Gastroenterol. 8: 114. https://doi.org/10.3748/wjg.v8.i1.114

•Zhu Y, Lu X, Wu D, Cai S, Li S, Teng X (2013). The effect of

Advances in Animal and Veterinary Sciences

manganese-induced cytotoxicity on mRNA expressions of HSP27, HSP40, HSP60, HSP70 and HSP90 in chicken spleen lymphocytes *in vitro*. Biol. Trace Elem. Res. 156: 144-152. https://doi.org/10.1007/s12011-013-9817-2

