Hepatotoxic effects induced by a traditional oral Anti-hyperglycemic Drug in healthy Mice

SHAGUFTA ANDLEEB^{1*}, ASMATULLAH², SHABANA SHAUKAT¹ & SIDRA NAWAZ²

¹Department of Zoology, Division of Science & Technology, University of Education, College Road, Lahore ²Department of Zoology, New Campus, University of the Punjab, Lahore

ABSTRACT

Metformin is an oral anti hyperglycemic drug used by the patients of diabetes all over the world. In present study, Metformin hydrochloride (Glucophage) was used to determine the histological changes in liver of mice. Twenty mice (4-5 weeks old) were given oral gavages of 0.1 ml of 0.00, 31.25, 125 and 500µg/g B.W (Complete). of Metformin prepared in distilled water, for 04 weeks daily. After 24 hours of last dose, the animals were anaesthetized torecoverliver tissues following fixation in Bouin's fluid and processing for histological preparation using different grades of alcohol and xylene for dehydration. These tissues were later on infiltrated with paraffin wax, sectioned to size of 4µm and stained with Hematoxylin and Eosin. The histological analysis revealed that metformin could cause adverse malformations like pyknosis, necrosis, and steatosis. **Keywords:** Metformin, Glucophage, Anti-hyperglycemic, Pyknosis, Necrosis, Steatosis

INTRODUCTION

Metformin is first line anti-diabetic drug which decreases plasma glucose and lipid profile levels in diabetic rats (Subhasree et al., 2015), and improves the insulin sensitivity index. ISI (Hivert et al., 2016). It is known to promote healthy aging by preventing sedentariness damages (Senesi et al., 2016) and weight loss (Malin & Kashyap, 2014). It is cardio protective (Argun et al., 2015; Sheta et al., 2016) and therapeutic agent for the treatment of lung, ovarian, colon and renal carcinoma (Abdelsatir et al., 2015; Al-Wahab et al., 2015; Guo et al., 2016; Tseng, 2016;Zhong et al., 2015). It reduces oxidative stress (Othman et al., 2016), attenuates the blood urea nitrogen and creatinine (Rafieian-Kopaei et al., 2013), and inflammation (Wang et al., 2015). Despite the risk of lactic acidosis (Lovas et al., 2000; Reeker et al., 2000; Pilmore, 2010) coupled with vomiting, diarrhea, hypothermia, hypotension and transitory blindness (Chu et al., 2003) metformin is a preferred forits positive results with dose management (DeFronzo et al., 2016; Decker et al., 2015;Garofalo et al., 2015).

Metformin enhances the action of insulin in liver (Hostalek *et al.*, 2015) and causes reversal of hepatocellular carcinoma (Ling *et al.*, 2014). It is recommended for prevention of liver damage (Bergheim *et al.*, 2006). It may improve NAFLD (Linden *et al.*, 2015), but unfortunately not under the pre-existing hepatic malignancies (Bhat *et al.*, 2015). Mechanism of action of metformin is combined effect of increased antioxidation, reduced mitochondrial ROS synthesis and inflammation (Cahova *et al.*, 2015). It also acts by inhibiting gluconeogenic gene expression in liver (Cao *et al.*, 2014; Madiraju *et al.*, 2014) and ameliorating through regeneration (Ismail *et al.*, 2015). Besides advantages, adverse effects of metformin have been encountered in form of lactic acidosis leading to hypovolemia, acute cardiorespiratory illness, severe sepsis and acute renal or hepatic failure (Balogh & Matyus, 2012).

MATERIALS AND METHODS

Animal Rearing

Twenty, Swiss Webster Albino male mice (*Musmusculus*) at the age of 4-5 weeks were raised in four cages ($14^{"}x \ 10^{"}x \ 7^{"}$). These mice were fed with commercially prepared Feed No.12, National feeds, Lahore with a constant supply of fresh drinking water throughout the experiment. Five mice were housed per cage in a room with controlled light (12hours light and dark cycle) and temperature ($25\pm2^{\circ}c$) maintained by heater with relative humidity of 40-55%.

Drug used

Metformin available in the tablet with the trade name "Glucophage" (500mg) (Merck

Pharmaceuticals Pvt. Ltd. Pakistan) was used in the study.

Grouping and Dose Preparation

Twenty mice were divided equally into four groups. These groups were given 0.00, 31.25, 125 and 500µg/g B.W. of metformin. Doses were prepared in distilled water in such a way that each 0.1 ml contained the desired concentration. These doses (0.1ml of each dose group) were given to mice once a day for 4 weeks, with the help of especially designed glass syringe by pumping into the gullet to minimize the wastage of dose.

Recovery of Organs

Animals of each dose group were sacrificed after 24 hours of the last dose. Intact liver tissues were recovered from each dose group and placed into normal saline. Subsequently these tissues were chopped into small pieces (3mm³) with sharp cutter, followed by preservation in Bouin's fluid (Prepared by mixing 70 ml of picric acid, 25 ml of glacial acetate and 5 ml of formalin) for 48 hours.

Histological Preparations

All tissues were processed for preparation of serial sections (4µm) using rotary microtome. Well air dried sections were further stained with hematoxylin and eosin.

Microscopic Study, Digital Photography and Processing

The slides were observed for histological study using trinocular microscope SWIFT (M4000-D). Selected sections were microphotographed with the help of digital camera BESTSCOPE (BUC2-500C) attached with the trinocular.

RESULTS

Histological analysis of cross section of liver from control group appeared with intact and normal association of sinusoids and hepatic cords. The binuclear hepatocytes were found in functional stage. Kupffer cells were in normal alignment along the lining of sinusoids (Fig 1A). A cross section of liver of adult male mice treated with 31.25µg/g B.W. of Glucophage, showed shrunken nuclei with deposition of collagen fibers which leads to pyknosis. Fat droplets were also seen in some areas (Fig 1B). A cross section of liver of adult male mice treated with 125µg/g B.W. of Glucophage, showed various abnormalities. In most areas, uni-nuclear cells with shrunken nuclei appeared as pyknotic hepatocytes which ultimately reached to necrosis. Sinusoids were highly diffused due to extra collagen and fat globules and became the cause of hepatic fibrosis (Fig 1C). A cross section of liver of adult male mice treated with 500µg/g B.W. of Glucophage, appeared with large volume of fat globules i.e. alcoholic liver. Extracellular matrix was increased due to deposition of collagen fibers which severely affected the nourishment of hepatocytes and resulted into necrosis (Fig 1D).

DISCUSSION

Metformin exposure has been found to induce malformations of varying intensities at different concentrations. In dose I (31.25µg/g B.W) and II (125µg/g B.W), smudge cells (cells lack identifiable cytoplasmic membranes and nuclear structures), balloon cells (hepatocytes that are injured but not vet dead), extra collagen fibers, karyorrhexis (nuclear fragmentation), fibrosis and necrosis was observed (Fig1B &C). These results are contrary to those of Conde et al., (2015) where metformin is found protective against necrosis. It inhibits HCC (Qu & Yang, 2015; Yang et al., 2015), however, at the same time, it has also been reported to induce hepatotoxicity in a 61-year-old obese man (Cone et al., 2010), and hepatocellular and cholestatic hepatic injury (Kutoh, 2005; Saadi et al., 2013).

In dose III (500µg/g B.W), macrovesicular steotosis, karyorrhexis and pyknosis was observed (Fig 1D). Such results were again found contrary to other findings where metformin is declared as therapeutic agent for hepatic steatosis through PRKA as well as SIRT1 and adenosine monophosphate-activated protein kinase pathways, and targeting the mammalian target of rapamycin signaling and anabolic processes (Song et al., 2015;Zheng et al., 2015; Sosnicki et al., 2016). Menget al. (2015) strengthened this concept with further elaboration that metformin even in low amount triggers the formation of AMPK complex. The involvement of AMPK as primary target was denied by Viollet et al. (2012) mentioning that it is actually mitochondrial respiratory chain complex and not AMPK responsible for protective action, however, this correlation of energy status and AMPK pathway has been explained recently. It is found that primary effect of metformin action is a decrease in cell energy status, which activates AMPK followed by a decrease in serum concentrations of insulin and insulin growth factor I (Sosnickiet al., 2016). Metformin improves liver injury in PCOs patients without influencing serum nonalcoholic steatohepatitis (Tan et al., 2015). In one study it is found to reverse the hepatic steatosis completely (Fu et al., 2015).

CONCLUSIONS

Findings of this study suggest that use of metformin, considering the associated health conditions, may become harmful during therapy.

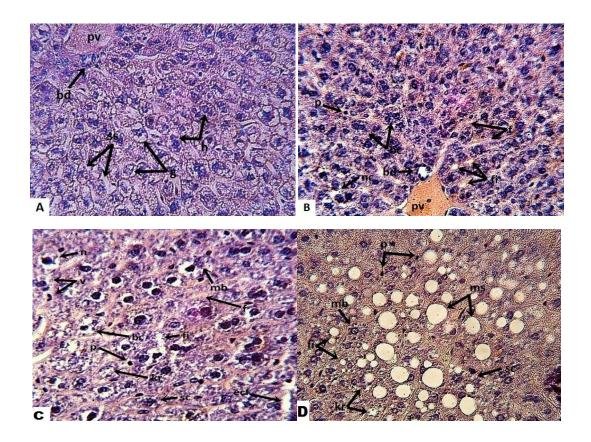

- Fig 1: Selected sections (H&Ex400) of liver of adult male mice of (A) treated with 0.00µg/g B.W showing intact and normal association of sinusoids and hepatic cords, a portal vein and normal deposition of glycogen around the nucleus of hepatocytes., (B) 31.25µg/g B.W, (C) 125µg/g B.W, and (D) 500 µg/g B.W of metformin (Glucophage) showing various defects.
- Note: h: hepatocytes; ss: sinusoids; pv: portal vein; bd: bile duct; g: glycogen; n: necrosis; mb: Mallory-denk body; f: fibrosis; fi: fatty infiltrate; v:vacuolation; bc: balloon cell; p:pyknosis; ecf; extra-collagen fibers; sc: smudge cells; kr: karyorrhexis; ms: macrovesicularsteotosis; nc: necrotic nuclei

REFERENCES

- Abdelsatir, A. A., Husain, N. E., Hassan, A. T., Elmadhoun, W. M., Almobarak, A. O. & Ahmed, M. H., 2015. Potential Benefit of Metformin as Treatment for Colon Cancer: the Evidence so Far. Asian Pac. J. Cancer Prev., 16:8053-8058.
- Al-Wahab, Z., Mert, I., Tebbe, C., Chhina, J., Hijaz, M., Morris, R. T., Ali-Fehmi, R., Giri, S., Munkarah, A. R. & Rattan, R., 2015. Metformin prevents aggressive ovarian cancer growth driven by highenergy diet: similarity with calorie restriction. Oncotarget.,6: 10908-10923.
- Argun, M., Uzum, K., Sonmez, M. F., Ozyurt, A., Karabulut, D., Soyersarica, Z., Cilenk, K. T., Unalmis, S., Pamukcu, O., Baykan, A., Narin, F., Elmali, F.& Narin, N., 2015. Cardioprotective effect of metformin against doxorubicin cardiotoxicity in rats. *Anatol. J. Cardiol.*, **16**:234-241.
- Balogh, Z. & Matyus, J., 2012. Proposal for the modification of metformin use in patients with chronic kidney disease. *Orv. Hetil.*,**153**: 1527-1535.
- Bergheim, I., Luyendyk, J. P., Steele, C., Russell, G. K., Guo, L., Roth, R. A. & Arteel, G.E., 2006. Metformin prevents endotoxin-induced liver injury after partial hepatectomy. *J. Pharmacol. Exp. Ther.*, **316**: 1053-1061.
- Bhat, A., Sebastiani, G. & Bhat, M., 2015. Systematic review: Preventive and therapeutic applications of metformin in liver disease. *World J. Hepatol.*, **7:** 1652-1659.
- Cahova, M., Palenickova, E., Dankova, H., Sticova, E., Burian, M., Drahota, Z., Cervinkova, Z., Kucera, O., Gladkova, C., Stopka, P., Krizova, J., Papackova, Z., Oliyarnyk, O. & Kazdova, L., 2015. Metformin prevents ischemia reperfusion-induced oxidative stress in the fatty liver by attenuation of reactive oxygen species formation. *Am. J. Physiol Gastrointest. Liver Physiol.*, **309:** 100-111.
- Cao, J., Meng, S., Chang, E., Beckwith-Fickas, K., Xiong, L., Cole, R.N., Radovick, S., Wondisford, F.E. & He, L., 2014. Low concentrations of metformin suppress glucose production in hepatocytes through AMP-activated protein kinase (AMPK). *J. Biol. Chem.*,**289**: 20435-20446.

- Chu, C. K., Chang, Y. T., Lee, B. J., Hu, S. Y., Hu, W. H. & Yang, D. Y., 2003. Metformin-associated lactic acidosis and acute renal failure in a type 2 diabetic patient. *J. Chin. Med. Assoc.*, **66**: 505-508.
- Conde, d.I.R., Vrenken, T.E., Buist-Homan, M., Faber, K.N. & Moshage, H., 2015. Metformin protects primary rat hepatocytes against oxidative stressinduced apoptosis. *Pharmacol. Res. Perspect.*,**3(2):** e00125.
- Cone, C.J., Bachyrycz, A.M. & Murata, G.H., 2010. Hepatotoxicity associated with metformin therapy in treatment of type 2 diabetes mellitus with nonalcoholic fatty liver disease. *Ann. Pharmacother.*, **44**: 1655-1659.
- Decker, S.O., Wortmann, M., Siegler, B.H., Ulrich, A., Hofer, S. & Brenner, T., 2015. Metformin-induced lactic acidosis : Severe symptoms with difficult diagnostics. *Anaesthesist*,**64:** 292-297.
- DeFronzo, R., Fleming, G.A., Chen, K. & Bicsak, T.A., 2016. Metformin-associated lactic acidosis: Current perspectives on causes and risk. *Metabolism*,**65**: 20-29.
- Fu, L., Bruckbauer, A., Li, F., Cao, Q., Cui, X., Wu, R., Shi, H., Zemel, M.B. & Xue, B., 2015. Interaction between metformin and leucine in reducing hyperlipidemia and hepatic lipid accumulation in diet-induced obese mice. *Metabolism*,64: 1426-1434.
- Garofalo, C., Iazzetta, N., Camocardi, A., Pacilio, M., Iodice, C., Minutolo, R., De, N. L. & Conte, G., 2015.Anti-diabetics and chronic kidney disease. *G. Ital. Nefrol.*, **32(5)**.
- Guo, Q., Liu, Z., Jiang, L., Liu, M., Ma, J., Yang, C., Han, L., Nan, K. & Liang, X., 2016. Metformin inhibits growth of human nonsmall cell lung cancer cells via liver kinase B-1-independent activation of adenosine monophosphate-activated protein kinase. *Mol. Med. Rep.*, **13**: 2590-2596.
- Hivert, M.F., Christophi, C.A., Franks, P.W., Jablonski, K.A., Ehrmann, D.A., Kahn, S. E., Horton, E.S., Pollin, T.I., Mather, K.J., Perreault, L., Barrett-Connor, E., Knowler, W.C. & Florez, J.C., 2016. Lifestyle and Metformin Ameliorate Insulin Sensitivity Independently of the Genetic Burden of Established Insulin Resistance Variants in Diabetes

Prevention Program Participants. *Diabetes*,**65:** 520-526.

- Hostalek, U., Gwilt, M. & Hildemann, S., 2015. Therapeutic Use of Metformin in Prediabetes and Diabetes Prevention. *Drugs*,**75**: 1071-1094.
- Ismail, T. A., Soliman, M. M. & Nassan, M. A., 2015. Molecular and immunohistochemical effects of metformin in a rat model of type 2 diabetes mellitus. *Exp. Ther. Med.*,**9**: 1921-1930.
- Kutoh, E., 2005. Possible metformin-induced hepatotoxicity. *Am. J. Geriatr. Pharmacother.*,**3:** 270-273.
- Linden, M. A., Lopez, K. T., Fletcher, J. A., Morris, E. M., Meers, G. M., Siddique, S., Laughlin, M. H., Sowers, J. R., Thyfault, J. P., Ibdah, J. A. & Rector, R. S., 2015. Combining metformin therapy with caloric restriction for the management of type 2 diabetes and nonalcoholic fatty liver disease in obese rats. *Appl. Physiol. Nutr. Metab.*,40:1038-1047.
- Ling, S., Tian, Y., Zhang, H., Jia, K., Feng, T., Sun, D., Gao, Z., Xu, F., Hou, Z., Li, Y. & Wang, L., 2014. Metformin reverses multidrug resistance in human hepatocellular carcinoma Bel7402/5 fluorouracil cells. *Mol. Med. Rep.*,**10**: 2891-2897.
- Lovas, K., Fadnes, D. J. & Dale, A., 2000. Metformin associated lactic acidosiscase reports and literature review. *Tidsskr. Nor Laegeforen.*,**120:**1539-1541.
- Madiraju, A. K., Erion, D. M., Rahimi, Y., Zhang, X. M., Braddock, D. T., Albright, R. A., Prigaro, B. J., Wood, J. L., Bhanot, S., MacDonald, M. J., Jurczak, M. J., Camporez, J. P., Lee, H. Y., Cline, G. W., Samuel, V. T., Kibbey, R. G.& Shulman, G. I., 2014. Metformin suppresses gluconeogenesis by inhibiting mitochondrial glycerophosphate dehydrogenase. *Nature*, **510**:542-546.
- Malin, S. K. & Kashyap, S. R., 2014. Effects of metformin on weight loss: potential mechanisms. *Curr. Opin. Endocrinol. Diabetes Obes.*,21:323-329.
- Meng, S., Cao, J., He, Q., Xiong, L., Chang, E., Radovick, S., Wondisford, F. E.& He, L., 2015. Metformin activates AMP-activated protein kinase by promoting formation of

the alphabetagamma heterotrimeric complex, *J.Biol. Chem.*, **290**: 3793-3802.

- Othman, E. M., Oli, R. G., Arias-Loza, P. A., Kreissl, M. C.& Stopper, H., 2016. Metformin Protects Kidney Cells From Insulin-Mediated Genotoxicity In Vitro and in Male Zucker Diabetic Fatty Rats. *Endocrinol.*,**157**:548-559.
- Pilmore, H. L., 2010. Review: metformin: potential benefits and use in chronic kidney disease. *Nephrol.*,**15:** 412-418.
- Qu, H. & Yang, X., 2015. Metformin inhibits angiogenesis induced by interaction of hepatocellular carcinoma with hepatic stellate cells. *Cell Biochem. Biophys.*, **71**: 931-936.
- Rafieian-Kopaei, M., Baradaran, A., Merrikhi, A., Nematbakhsh, M., Madihi, Y.& Nasri, H., 2013. Efficacy of Co-administration of Garlic Extract and Metformin for Prevention of Gentamicin-Renal Toxicity in Wistar Rats: A Biochemical Study. Int. J. Prev. Med.,4:258-264.
- Reeker, W., Schneider, G., Felgenhauer, N., Tempel, G.& Kochs, E., 2000. Metformininduced lactic acidosis. *Dtsch. Med. Wochenschr.*,**125:** 249-251.
- Saadi, T., Waterman, M., Yassin, H. & Baruch, Y., 2013. Metformin-induced mixed hepatocellular and cholestatic hepatic injury: case report and literature review. *Int. J. Gen. Med.*,**6**:703-706.
- Senesi, P., Montesano, A., Luzi, L., Codella, R., Benedini, S. & Terruzzi, I., 2016. Metformin Treatment Prevents Sedentariness Related Damages in Mice. J. Diabetes Res.,2016: 8274689.
- Sheta, A., Elsakkar, M., Hamza, M. & Solaiman, A., 2016. Effect of metformin and sitagliptin on doxorubicin-induced cardiotoxicity in adult male albino rats. *Hum. Exp. Toxicol.*,**35:** 1227-1239.
- Song, Y. M., Lee, Y. H., Kim, J. W., Ham, D. S., Kang, E. S., Cha, B. S., Lee, H. C., & Lee, B. W., 2015. Metformin alleviates hepatosteatosis by restoring SIRT1mediated autophagy induction via an AMP-activated protein kinaseindependent pathway. *Autophagy*,**11**: 46-59.
- Sosnicki, S., Kapral, M. & Weglarz, L., 2016. Molecular targets of metformin antitumor action. *Pharmacol. Rep.*,**68**: 918-925.
- Subhasree, N., Kamella, A., Kaliappan, I., Agrawal, A.& Dubey, G. P., 2015. Antidiabetic and antihyperlipidemic

activities of a novel polyherbal formulation in high fat diet/streptozotocin induced diabetic rat model. *Indian J. Pharmacol.*.**47**: 509-513.

- Tan, S., Vollmar, N., Benson, S., Sowa, J. P., Bechmann, L. P., Gerken, G., Fuhrer, D. & Canbay, A., 2015. Liver Injury Indicating Fatty Liver but Not Serologic NASH Marker Improves under Metformin Treatment in Polycystic Ovary Syndrome. *Int. J. Endocrinol.*, 2015: 254169.
- Tseng, C. H., 2016. Use of metformin and risk of kidney cancer in patients with type 2 diabetes. *Eur. J. Cancer*,**52**: 19-25.
- Viollet, B., Guigas, B., Sanz, G. N., Leclerc, J., Foretz, M.& Andreelli, F., 2012. Cellular and molecular mechanisms of metformin: an overview. *Clin. Sci. (Lond)*,**122:** 253-270.
- Wang, Z. S., Liu, X. H., Wang, M., Jiang, G. J., Qiu, T., Chen, Z. Y.& Wang, L., 2015.

Metformin attenuated the inflammation after renal ischemia/reperfusion and suppressed apoptosis of renal tubular epithelial cell in rats. *Acta Cir. Bras.*,**30**: 617-623.

- Yang, X., Sun, D., Tian, Y., Ling, S.& Wang, L.,2015. Metformin sensitizes hepatocellular carcinoma to arsenic trioxide-induced apoptosis by downregulating Bcl2 expression. *Tumour. Biol.*,**36**: 2957-2964.
- Zheng, J., Woo, S. L., Hu, X., Botchlett, R., Chen, L., Huo, Y.& Wu, C., 2015. Metformin and metabolic diseases: a focus on hepatic aspects.
- Zhong, Z. H., Zhong, Z. Y., Zhu, Z. T., Li, C., Zhang, C. Y., Tong, M. & Jiang, H. M., 2015. Effect of metformin on the proliferation and apoptosis of the renal cancer cell line 786-O and the underlying mechanisms. *J.Buon.*, **20**: 1244-1249.