Research Article



Comparative Effects of *Phyllanthus niruri* and *Plantago major* in Carbon Tetrachloride Intoxicated Rats

ASMAA KHAMIS¹, OSAMA ABDALLA¹, MOHAMED HASHEM², NOHA ABDELNAEIM^{1*}

¹Department of Clinical Pathology, Faculty of Veterinary Medicine, Suez Canal University, 41522, Egypt; ²Department of Clinical Pathology, Faculty of Veterinary Medicine, Zagazig University, 44519, Egypt.

Abstract | Liver damage is recognized as a severe global health issue. *Phyllanthus niruri* (PN) and *Plantago major* (PM) are herbal plants that are supposed to have hepatoprotective properties. This study aimed to compare the effects of both medicinal plant extracts on rats intoxicated with carbon tetrachloride (CCl₄). A total of 60 male albino rats were equally distributed in six groups. The first group received purified water and was kept as a control. The second and third groups were given oral PN and PM (500 mg/kg/day) for 31 days, respectively. The fourth group was intraperitoneally injected with CCl₄ (2 ml/kg/day) on days 15 and 16 of the experiment. The fifth and sixth groups received oral PN and PM (500 mg/kg/day), respectively, for 31 days and were injected with CCl₄ on days 15 and 16. On days 17 and 32 of the trial, liver specimens were gathered for estimation of malondialdehyde (MDA), antioxidants, apoptotic markers, cytokines, and histopathological changes. Our results revealed a significantly increased MDA, caspase-3, p53, tumor necrosis factor- α , interleukin (IL)-1 β , IL-18 and, IL-10, and a significant decline in glutathione and superoxide dismutase in the CCl₄ group. However, intoxicated groups treated with PN and PM showed marked improvement in the measured parameters. Therefore, PN and PM have antioxidant and anti-inflammatory effects, especially PM, which showed better improvement than PN against CCl₄ hepatotoxicity in rats.

Keywords | Phyllanthus niruri, Plantago major, carbon tetrachloride, hepatotoxicity, histopathology, apoptotic markers

Received | March 24, 2022; Accepted | May 08, 2022; Published | June 18, 2022

*Correspondence | Noha Abdelnaeim, Department of Clinical Pathology, Faculty of Veterinary Medicine, Suez Canal University, 41522, Egypt; Email: Noha. atallah@vet.suez.edu.eg

Citation | Khamis A, Abdalla O, Hashem M, Abdelnaeim N (2022). Comparative effects of *Phyllanthus niruri* and *Plantago major* in carbon tetrachloride intoxicated rats. Adv. Anim. Vet. Sci. 10(7):1444-1450.

DOI | https://dx.doi.org/10.17582/journal.aavs/2022/10.7.1444.1450 ISSN (Online) | 2307-8316



Copyright: 2022 by the authors. Licensee ResearchersLinks Ltd, England, UK. This article is an open access article distributed under the terms and conditions of the Creative Commons Attribution (CC BY) license (https://creativecommons. org/licenses/by/4.0/).

INTRODUCTION

The liver is vital for metabolizing and detoxifying medicines, environmental toxins, microbial metabolites, and certain pharmaceutical preparations, which are the leading causes of hepatic injury worldwide (Upadhyay et al., 2008; Pandit et al., 2012). Carbon tetrachloride (CCl₄) is a xenobiotic that is commonly utilized to initiate hepatic tissue damage in laboratory animals (El-Sayed et al., 2015). In the liver, cytochrome P450 transformed CCl₄ into highly reactive metabolites, resulting in an excess of free radicals and a drop in hepatic antioxidant markers (Kanter et al., 2005). Consequently, reducing the free radicals could

combat hepatotoxicity (Zhang et al., 2015). Several studies have proved the antioxidant properties of food-derived phenolic compounds, which protect the liver against hepatotoxicity (Liu et al., 2014). Hence, herbal alternatives have received much consideration as safe treatments for this issue (Ezzat et al., 2020).

Phyllanthus niruri (PN) is a plant related to the Euphorbiaceae family that possesses various medicinal properties, such as antiulcer, antitumor, anticarcinogenic, hypolipidemic, antiviral, and antioxidant activities (Baskaran et al., 2010). Many disorders can be treated with PN, including dyspepsia, diuretics, jaundice, hyperglycemia,

and kidney stones removal (Bagalkotkar et al., 2006). PN is an effective treatment for gallstones and kidney stones (Chughtai, 2016).

Plantago major (PM) belongs to the Plantaginaceae family (Nazarizadeh et al., 2013). PM contains a variety of bioactive chemicals, including flavonoids, pectin, terpenoids, iridoid, tannins, and glycosides that have antioxidant and antiinflammatory properties (Zubair et al., 2011; Nazarizadeh et al., 2013). Previous studies discovered that this herb has other therapeutic properties, such as hepatoprotective (Hussan et al., 2015a), immunomodulating, and anticarcinogenic activities (Zubair et al., 2011).

This study aimed to assess the effects of PN and PM on the redox state, apoptotic markers, pro-inflammatory, and anti-inflammatory cytokines, as well as histopathological examination in CCl_4 -intoxicated rats.

MATERIALS AND METHODS

CHEMICALS

CCl₄ was procured from Merck (Darmstadt, Germany). The kits used to assess oxidative stress and antioxidant biomarkers were bought from Biodiagnostic Co. (Giza, Egypt). Caspase-3 and tumor protein P53 were evaluated using the kits from MyBioSource (San Diego, USA). Cytokine kits were acquired from Boster Biological Technology (California, U.S.A).

PREPARATION OF PLANT EXTRACTS

PN was obtained from Madurai (Tamil Nadu, India) and PM from the canal banks of the Nile delta (Egypt). The dried aerial parts of each plant (1500 g) were turned into powder using a mortar and ceramic grinder. Cold extraction was performed on the dried plant matter by soaking it in 70% ethanol for 2 days at ambient temperature with discontinuous shaking. Afterward, it was filtered using Whatman filter paper No. 1 (125 mm). The filtrate was dried in an oven at 40 °C for 2-3 hours daily to obtain a semi-solid mass. The dried extract was then weighed and stored in container at 4 °C (Nofal et al., 2016; Ezzat et al., 2020).

Animals and experimental design

Sixty healthy albino male rats (150–180 g B.Wt) were purchased from the Laboratory Animal House of the Faculty of Veterinary Medicine, Suez Canal University in Egypt. The animals were kept in separate, clean, and disinfected metal cages (10 rats per cage) with a 12hour light/darkness cycle and a constant temperature of approximately 25 °C. Water and food were regularly given to the animals. The experimental scheme was accepted by the Research Ethical Committee of the Faculty of

Veterinary Medicine, Suez Canal University, Ismailia, Egypt (approval no. 2019015). All possible measures were taken to reduce rat suffering.

All rats were given a 2-week acclimatization period before the start of the study. Six equal groups of rats were formed. The first group received purified water and was kept as a control, while the second group was given PN (500 mg/ kg B.Wt) daily by stomach tube for 31 days (Muhammad et al., 2020). The PM was given to the third group at a dosage of 500 mg/kg B.Wt every day by stomach tube for 31 days (Eldesoky et al., 2018). The fourth group (CCl₄) intraperitoneally received 2 ml/kg B.Wt/day of CCl₄ (Venkatesh et al., 2010) dissolved in olive oil (1:1) on days 15 and 16 of the trial. The fifth and sixth groups were given 500 mg/kg B.Wt of PN and PM extracts, respectively, by stomach tube each day, followed by CCl₄ injections on days 15 and 16, and then PN and PM extracts for another 2 weeks.

TISSUE SAMPLING

The rats were sedated with isoflurane and then euthanized, and liver tissues were extracted for redox state, apoptotic markers, cytokines, and histological analyses on days 17 and 32 of the trial. One gram of liver sample was collected and homogenized with 5–10 ml of chilled buffer. The homogenate was centrifuged for 30 min at 5000 rpm to eliminate cell debris. The supernatant was stored at -80 °C to assess the malondialdehyde (MDA) levels, reduced glutathione (GSH), and superoxide dismutase (SOD) levels, in addition to apoptotic markers (caspase-3 and tumor protein P53), and cytokines (tumor necrosis factor [TNF]- α , interleukin [IL-]-1 β , IL-18, and IL-10). Liver samples from each group were also taken and preserved in 10% formalin for histological evaluation.

Assay OF HEPATIC MDA AND ANTIOXIDANT MARKERS MDA was assessed in the liver homogenate according to Ohkawa et al. (1979). GSH and SOD levels were determined as described by Beutler et al. (1963) and Nishikimi et al. (1972), respectively.

Apoptotic markers and cytokine assessment

The levels of caspase-3, tumor protein P53 (P53), TNF- α , IL-1, IL18, and IL10 in tissue homogenates were determined using an enzyme-linked immunosorbent assay as reported by Somade et al. (2020).

HISTOPATHOLOGY

Liver tissue specimens were fixed for at least 1 day in 10% formalin. All fixed samples were dehydrated before embedding in paraffin. Then thin paraffin sections were prepared and stained with hematoxylin and eosin as reported by Bancroft et al. (1996).

STATISTICAL ANALYSIS

The Statistical Package for the Social Science software version 20.0 was used to collect data and perform a one-way analysis of variance. Then, Tukey's multiple comparison test was used to compare the means. *P*-values of ≤ 0.05 were considered significant. The results were presented as means \pm standard errors (Landau and Everitt, 2003).

RESULTS

HEPATIC MDA AND ANTIOXIDANT BIOMARKERS

Table 1 shows the effects of different treatments on the hepatic MDA and antioxidant biomarkers (GSH and SOD) on days 17 and 32 of the experiment. The groups treated with PN and PM showed no significant changes in the MDA levels compared with the control group. However, in the CCl₄ intoxicated group, CCl₄ administration resulted in a considerable rise compared to the control. Meanwhile, in the PN-CCl₄ and PM-CCl₄ groups the pretreatment with PN or PM caused a marked decrease in liver MDA content compared to the CCl₄ group. The hepatic GSH did not display any considerable changes in the PN and PM groups compared with the control group. However, the CCl₄ intoxicated group showed a substantial decrease in GSH compared to the control. The PN-CCl₄ and PM-CCl₄ groups showed numerical elevations compared with the CCl₄ group. The PN and PM groups did not show any significant changes in the SOD levels compared to the control. SOD dramatically declined in the CCl₄ compared to the control. On day 17, the PN-CCl₄ and PM-CCl₄ groups revealed a numerical increase in the SOD level compared to the CCl. group. However, on day 32, SOD numerically increased in the PN-CCl₄ group, while it dramatically increased in the $PM-CCl_4$ group compared with the CCl_4 group.

TISSUE APOPTOTIC MARKERS

The effects of different treatments on apoptotic markers on days 17 and 32 of the experiment are shown in Figure 1. The liver apoptotic marker concentrations (caspase-3

Advances in Animal and Veterinary Sciences

and P53) in the PN and PM groups were not significantly different from those in the control group. Conversely, the CCl_4 intoxication significantly raised the apoptotic markers in the CCl_4 group compared with the control. On day 17 of the experiment, the PN-CCl_4 and PM-CCl_4 groups exhibited a marked decrease in caspase-3 and P53 compared to the CCl_4 group. However, on day 32 of the experiment, caspase-3 numerically decreased in the PN-CCl_4 group but dramatically decreased in the PM-CCl_4 group compared to the CCl_4 group. P53 significantly decreased in both the PN-CCl_4 and PM-CCl_4 group. CCl_4 and PM-CCl_4 group.

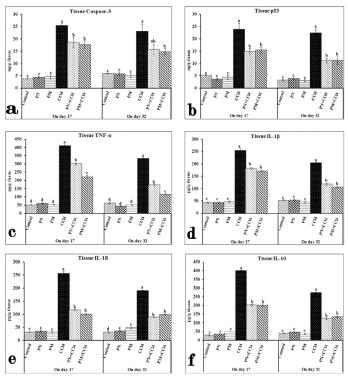

Figure 1: Protective effects of Phyllanthus niruri (PN) and Plantago major (PM) on CCl₄ intoxicated rats. (A) Tissue Caspase-3; (B) Tissue P53; (C) TNF- α ; (D) IL-1 β ; (E) IL-18; (F) IL-10. Data show the mean ± SEM (n= 10). Columns with different superscripts refer to significant differences (P ≤ 0.05) between the groups.

Table 1: Hepatic malondialdehyde and antioxidant biomarkers in different animal groups at days 17 and 32 post-treatment.

Groups	Parameters					
	On day 17 post treatments			On day 32 post treatments		
	MDA (nmol /g tissue)	GSH (mmol /g tissue)	SOD (U/g tissue)	MDA (nmol/g tissue)	GSH (mmol/g tissue)	SOD (U/g tissue)
Control	$5.47 \pm 0.15^{\circ}$	$44.67 \pm 1.45^{\circ}$	67.33 ± 1.20^{ab}	$5.27 \pm 0.38^{\circ}$	49.67 ± 0.88^{a}	69.67 ± 1.45^{a}
PN	$6.10 \pm 0.96^{\circ}$	48.0 ± 1.73^{a}	$77.33 \pm 2.03^{\circ}$	$4.73 \pm 0.74^{\circ}$	48.33 ± 0.88^{a}	76.33 ± 2.03^{a}
PM	$6.27 \pm 0.95^{\circ}$	48.33 ± 3.76^{a}	$62.33 \pm 2.60^{\text{b}}$	$5.43 \pm 0.39^{\circ}$	50.33 ± 1.45^{a}	73.33 ± 3.84^{a}
CCl ₄	42.33 ± 3.76^{a}	11.70 ± 1.68^{b}	$28.33 \pm 0.88^{\circ}$	25.33 ± 2.03^{a}	19.33 ± 0.88^{b}	$34.0 \pm 3.21^{\circ}$
PN+ CCl ₄	$21.27 \pm 0.93^{\text{b}}$	$21.27 \pm 3.98^{\text{b}}$	$36.67 \pm 2.60^{\circ}$	14.17 ± 1.60^{b}	$26.0 \pm 2.52^{\rm b}$	39.33 ± 0.88^{bc}
PM+ CCl ₄	$19.63 \pm 2.30^{\text{b}}$	$21.0 \pm 2.21^{\text{b}}$	$35.67 \pm 3.38^{\circ}$	11.37 ± 0.78^{b}	$25.67 \pm 2.40^{\rm b}$	$47.33 \pm 0.33^{\text{b}}$

Data are expressed as means \pm SEM (n = 10). Mean values within the same column having different superscript letters are significant at $P \le 0.05$. PN: *Phyllanthus niruri*; PM: *Plantago major*; CCl₄: carbon tetrachloride.

Advances in Animal and Veterinary Sciences

Figure 1 reveals the influence of CCl_4 and different treatments on the pro-inflammatory cytokines (TNF- α , IL-1 β , and IL18) and the anti-inflammatory cytokine (IL10) in the hepatic tissues of different animal groups on days 17 and 32 of the experiment. All the measured cytokines showed no significant variations in the PN and PM groups compared to the control group. However, intoxication with CCl_4 caused a considerable rise in the cytokines, compared to the control group. All cytokine levels in the PN-CCl₄ and PM-CCl₄ groups revealed a considerable decrease compared to the CCl₄ group.

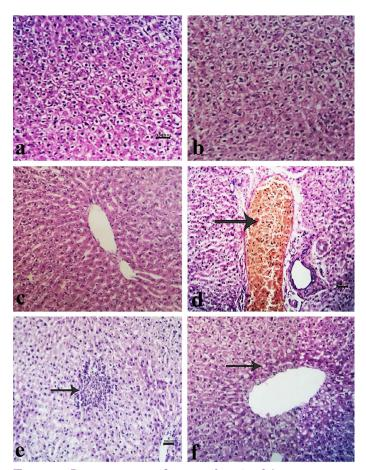

Figure 2: Liver sections of rats on day 17 of the experiment showing (a, b, c) normal hepatic tissue. Moderate blood vessel congestion (arrow), perivascular edema, bile duct hyperplasia, and degenerated hepatocytes (d). A mild focal area of fibroblastic proliferation (arrow) along with mild to moderate vacuolar degeneration of hepatocytes (e). Mild vacuolation of hepatocytes (arrow) (f). (a) control group; (b) *Phyllanthus niruri* (PN)group; (c) *Plantago major* (PM) group; (d) CCl₄ group; (e) PN-CCl₄group; (f) PM-CCl₄ group.

HISTOPATHOLOGY

The histopathological changes in separate groups on day 17 of the experiment are presented in Figure 2a-f. The livers of the control group revealed normal tissue architecture and cellular features. The livers of most rats that are given

July 2022 | Volume 10 | Issue 7 | Page 1447

ethanolic PN extract exhibited normal hepatic parenchyma along with mild hepatic blood vessel congestion in a few cases. Hepatic tissue appeared to be normal in the PM group, with slight sinusoidal dilatation in some cases. Liver sections from the CCl₄ group, revealed diffuse hepatic cell vacuolation, a periductal proliferation of fibroblast cells, and von kupffer cells with mild perivascular edema and hepatic blood vessel congestion. Mild to moderate hyperplasia of bile ducts and focal necrosis of some hepatic cells were also observed. Liver sections in the PN-CCL₄ group exhibited a focal area of fibroblast and von kupffer cell proliferation with only a few mononuclear cell infiltrations and mild to moderate vacuolar degeneration of hepatocytes. Diffuse vacuolar degeneration was seen in the liver sections of the PM-CCL₄ group.

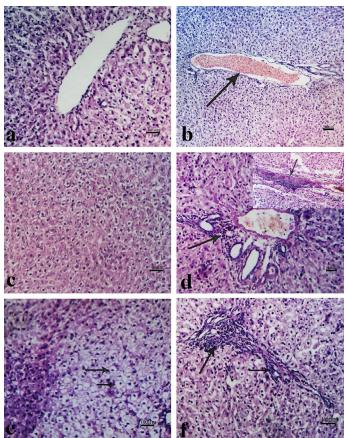

Figure 3: Liver sections of rats on day 32 of the experiment showing (a, b, c) fairly normal hepatic tissue in addition to mild congestion (b). Moderate congestion, bile duct hyperplasia (arrow), degenerated hepatocytes, and severe focal fibrosis (arrow in the window) (d). Mild vacuolation of hepatocytes (arrow) (e). A focal area of fibroblastic proliferation along with moderate hepatocytes vacuolation (arrow) (f). (a) control group; (b) *Phyllanthus niruri* (PN) group; (c) *Plantago major* (PM) group; (d) CCl₄ group; (e) PN-CCl₄group; (f) PM-CCl₄group.

Figure 3a-f illustrates the histopathological alterations in different groups on day 31 of the experiment. The liver of the normal group showed hepatic parenchyma with

Advances in Animal and Veterinary Sciences

regular tissue construction and cellular features. On a few occasions, liver sections from the PN group exhibited minor hepatic blood vessel congestion. The hepatic tissue architecture and cellular features in the liver of rats that were given PM ethanolic extract appeared to be normal. Contrastingly, the hepatic tissue from the CCl₄ group demonstrated perivascular edema, a focal area of coagulative necrosis, and hepatic blood vessel congestion. A considerably localized aggregation of proliferated fibroblasts and von kupffer cells were seen in some liver sections. However, the liver from the PN-CCL₄ group showed a focal region of hepatic vacuolation, which was characterized by hydropic degeneration. A mild focal area of proliferating fibroblasts was seen in a few cases in the PM-CCL₄ group, along with mildly dilated sinusoids and moderate vacuolation of hepatocytes.

DISCUSSION

The pathogenesis of liver disorders is thought to be influenced by oxidative stress (Siegel et al., 2014). Cytochrome P450 biotransforms CCl, into free radicals in the liver, causing membrane lipid breakdown and lipid peroxidation. Eventually, cell membrane integrity is lost, resulting in liver injury (Lee and Jeong, 2002). Our findings revealed that the CCl₄ administration induced a considerable rise in the hepatic MDA content and a marked drop in antioxidant biomarker concentrations (GSH and SOD). These findings matched those of Alayunt et al. (2019), who stated that rats intoxicated with CCl₄ had higher serum MDA levels and lower GSH concentrations. The PN-CCl₄ group exhibited a significant MDA level reduction and a numerical GSH and SOD elevation. Our findings supported previous studies, which found a decline in MDA and a rise in GSH and SOD after using PN (Manjrekar et al., 2008; Muhammad et al., 2020). This could be attributed to the efficacy of PN in liver disease treatment by inhibiting reactive oxygen species and lipid peroxidation (Gressner et al., 2007). Additionally, in the PM-CCl₄ group, MDA was significantly lower, whereas GSH was numerically higher and SOD was significantly higher. These investigations came in line with Hussan et al. (2015a), who reported an improved MDA and an increased in GSH and SOD after PM administration, which possesses antioxidant action due to the incidence of high phenolic compounds, flavonoids, alkaloids, terpenoids, and vitamin C levels.

Apoptosis is a basic cellular mechanism that helps prevent tumorigenesis by removing damaged cells in different physiological and pathological conditions (Somade et al., 2020). Our study revealed that, caspase 3 levels significantly increased in CCl_4 - intoxicated rats, which may be due to oxidative stress and inflammatory induction (Hariri et al., 2010). Additionally, rats intoxicated with CCl_4 revealed a marked increase in the P53 level, which is accumulated in hepatocytes in liver diseases as a result of hepatocyte apoptosis (Liu et al., 2016). Our findings were coming in harmony with Guo et al. (2013), who reported that CCl_4 upregulates the p53 expression. However, the PN-CCl₄ and PM-CCl₄ groups exhibited a considerably decreased caspase-3 and p53 compared to the CCl_4 group. This decreased apoptotic markers indicated an improved hepatic injury.

Excessive inflammation is also an essential feature related to CCl₄-induced liver damage (Yu et al., 2014). The free radicals resulting from CCl, intoxication are also thought to generate the inflammatory response in the liver by activating macrophages, which then generate TNF and further proinflammatory cytokines (Li et al., 2021b). These cytokines, particularly TNF- and IL-1 β , have a critical function in liver damage, by maintaining hepatic inflammation (Shin et al., 2013). Thereby, enhancing the antioxidant system as a key factor in preventing oxidative stress in the liver (Li et al., 2021a). Our study revealed considerably increased pro-inflammatory cytokines (TNF- α , IL-1 β , and IL18) and anti-inflammatory cytokine (IL10) in the hepatic tissues of CCl₄-intoxicated rats. Our results agreed with Zhao et al. (2021), who found an increased TNF- α , IL-1 β , and IL-18 blood levels in mice after CCl₄ intoxication. Additionally, our results were consistent with Ezzat et al. (2020), who revealed that CCl_{4} intoxication significantly increased IL10. However, PN pretreatment significantly improved the measured cytokines in the CCl₄ intoxicated rats. This could be due to PN's anti-inflammatory qualities, as indicated by cytokine inhibition as a probable method of hepatoprotection, besides its antioxidant capabilities (Ezzat et al., 2020). Similarly, the PM-CCl₄ group exhibited significant cytokine amelioration due to the antiinflammatory property of the PM (Hussan et al., 2015b). The cytokine results in different groups were confirmed by the histopathological examination. The hepatic tissues of the CCl₄ intoxicated rats revealed inflammation signs, such as localized proliferated fibroblast and von kupffer cell aggregation. The persistent inflammatory response has the potential to enhance tissue damage (Hussan et al., 2015b). However, the PN-CCl₄ and PM-CCl₄ groups showed considerable amelioration in the hepatic tissue, which could be attributed to inflammatory reaction inhibition.

In conclusion, CCl_4 produced severe toxicity in rats. PN and PM supplementation curtailed the toxic effects of CCl_4 as they exhibited markedly improved in antioxidant status, apoptotic markers, and inflammatory cytokines. Histopathological examination established the ameliorative potentials of both plant extracts as reflected in liver histoarchitecture restoration that was initially distorted by the toxicant. PM was more beneficial than PN. However,

<u>OPENÔACCESS</u>

Advances in Animal and Veterinary Sciences

both plants have potentials that can be exploited in liver disease management.

NOVELTY STATEMENT

This study was the first to demonstrate the ameliorative effect of *Phyllanthus niruri* and *Plantago major* on the levels of the apoptotic markers (caspase-3 and tumor protein P53) against carbon tetrachloride toxicity. This indicates that these herbal plants have an anti-apoptotic effect.

AUTHOR'S CONTRIBUTION

AK: Sample collection and lab analysis. NA: Write the manuscript. OA & MH: Idea, design and revision.

CONFLICT OF INTEREST

The authors have declared no conflict of interest.

REFERENCES

- Alayunt N, Aksoy L, Karafakioğlu YS, Sevimli S(2019). Assessment of anti-inflammatory and antioxidant properties of safranal on CCI4-induced oxidative stress and inflammation in rats. Ann. Acad. Bras. Cienc., 91(2): e20181235. https://doi. org/10.1590/0001-3765201920181235
- Bagalkotkar G, Sagineedu S, Saad M, Stanslas J (2006). Phytochemicals from Phyllanthus niruri Linn. and their pharmacological properties. A review. J. Pharm. Pharmacol., 58(12): 1559-1570. https://doi.org/10.1211/jpp.58.12.0001
- Bancroft J, Stevens A, Turner DJM (1996). Theory and practice of histological techniques 4th ed. Churchill Living Stone, New York Edinburgh, 20.
- Baskaran M, Periyasamy L, Rajagopalan R (2010). Effect of Phyllanthus niruri on alcohol and polyunsaturated fatty acid induced oxidative stress in liver. Int. J. Pharm. Pharm. Sci., 2(4): 58-62.
- Beutler E, Duron O, Kelly BM (1963). Improved method for the determination of blood glutathione. J. Lab. Clin. Med., 61: 882-888.
- Chughtai B (2016). Healing in urology: Clinical guidebook to herbal and alternative therapies, World Scientific, Singapore, pp. 280. https://doi.org/10.1142/9758
- El-Sayed YS, Lebda MA, Hassinin M, Neoman SA (2015). Chicory (*Cichorium intybus* L.) root extract regulates the oxidative status and antioxidant gene transcripts in CCl4induced hepatotoxicity. PLoS One, 10(3): e0121549. https:// doi.org/10.1371/journal.pone.0121549
- Eldesoky AH, Abdel-Rahman RF, Ahmed OK, Soliman GA, Saeedan AS, Elzorba HY, Elansary AA, Hattori M (2018). Antioxidant and hepatoprotective potential of Plantago major growing in Egypt and its major phenylethanoid glycoside, acteoside. J. Food Biochem., 42(5): e12567. https://doi.org/10.1111/jfbc.12567
- Ezzat MI, Okba MM, Ahmed SH, El-Banna HA, Prince A, Mohamed SO, Ezzat SM (2020). In-depth hepatoprotective mechanistic study of Phyllanthus niruri: *In vitro* and *in vivo* studies and its chemical characterization. PLoS One, 15(1): e0226185. https://doi.org/10.1371/journal.pone.0226185

- Gressner OA, Weiskirchen R, Gressner AM (2007). Biomarkers of liver fibrosis: clinical translation of molecular pathogenesis or based on liver-dependent malfunction tests. Clin. Chim. Acta, 381(2): 107-113. https://doi.org/10.1016/j. cca.2007.02.038
- Guo XL, Liang B, Wang XW, Fan FG, Jin J, Lan R, Yang, JH, Wang XC, Jin L, Cao Q (2013). Glycyrrhizic acid attenuates CCl₄-induced hepatocyte apoptosis in rats via a p53mediated pathway. World J. Gastroenterol., 19(24): 3781-3791. https://doi.org/10.3748/wjg.v19.i24.3781
- Hariri AT, Moallem SA, Mahmoudi M, Memar B, Hosseinzadeh H (2010). Sub-acute effects of diazinon on biochemical indices and specific biomarkers in rats: protective effects of crocin and safranal. Food Chem. Toxicol., 48(10): 2803-2808. https://doi.org/10.1016/j.fct.2010.07.010
- Hussan F, Basah RHO, Yusof MRM, Kamaruddin NA, Othman F (2015a). Plantago major treatment enhanced innate antioxidant activity in experimental acetaminophen toxicity. Asian Pac. J. Trop. Biomed., 5(9): 728-732. https://doi. org/10.1016/j.apjtb.2015.06.013
- Hussan F, Mansor AS, Hassan, SN, Kamaruddin TNE, Tasnim TN, Budin SB, Othman F (2015b). Anti-inflammatory property of Plantago major leaf extract reduces the inflammatory reaction in experimental acetaminopheninduced liver injury. Evid. Based Complement. Altern. Med., 2015: 347861. https://doi.org/10.1155/2015/347861
- Kanter M, Coskun O, Budancamanak M (2005). Hepatoprotective effects of Nigella sativa l and Urtica dioica l on lipid peroxidation, antioxidant enzyme systems and liver enzymes in carbon tetrachloride-treated rats. World J. Gastroenterol., 11(42): 6684-6688. https://doi.org/10.3748/ wjg.v11.i42.6684
- Landau S, Everitt BS (2003). A handbook of statistical analyses using SPSS, Chapman and Hall/CRC, New York. https:// doi.org/10.1201/9780203009765
- Lee KJ, Jeong HG (2002). Protective effect of Platycodi radix on carbon tetrachloride-induced hepatotoxicity. Food Chem. Toxicol., 40(4): 517-525. https://doi.org/10.1016/S0278-6915(01)00104-1
- Li R, Yang W, Yin Y, Ma X, Zhang P, Tao K (2021a). 4-OI attenuates carbon tetrachloride-induced hepatic injury via regulating oxidative stress and the inflammatory response. Front. Pharmacol., 12: 651444. https://doi.org/10.3389/fphar.2021.651444
- Li X, Liu X, Zhang Y, Cheng C, Fan J, Zhou J, Garstka MA, Li Z (2021b). Hepatoprotective effect of apolipoprotein A4 against carbon tetrachloride induced acute liver injury through mediating hepatic antioxidant and inflammation response in mice. Biochem. Biophys. Res. Commun., 534: 659-665. https://doi.org/10.1016/j.bbrc.2020.11.024
- Liu B, Shi Y, Peng W, Zhang Q, Liu J, Chen N, Zhu R (2016). Diosmetin induces apoptosis by upregulating p53 via the TGF-β signal pathway in HepG2 hepatoma cells. Mol. Med. Rep., 14(1): 159-164. https://doi.org/10.3892/ mmr.2016.5258
- Liu J, Wang X, Liu R, Liu Y, Zhang T, Fu H, Hai C (2014). Oleanolic acid co-administration alleviates ethanolinduced hepatic injury via Nrf-2 and ethanol-metabolizing modulating in rats. Chem. Biol. Interact., 221: 88-98. https://doi.org/10.1016/j.cbi.2014.07.017
- Manjrekar AP, Jisha V, Bag PP, Adhikary B, Pai MM, Hegde A, Nandini M (2008). Effect of Phyllanthus niruri Linn. treatment on liver, kidney and testes in CCl4 induced

Advances in Animal and Veterinary Sciences

OPEN OACCESS

hepatotoxic rats. Indian J. Exp. Biol., 46(7): 514-520.

- Muhammad AA, Ibrahim RB, Aminu C, Abbas AY, Kabiru A, Bisallah CI (2020). Activity of aqueous extract of Phyllanthus niruri Linn in 2, 4-dinitrophenylhydrazine induced anaemic rats. J. Pharm. Pharmacol., 4(3): 79-95.
- Nazarizadeh A, Mikaili P, Moloudizargari M, Aghajanshakeri S, Javaherypour S (2013). Therapeutic uses and pharmacological properties of Plantago major L. and its active constituents. J. Basic Appl. Sci. Res., 3(9): 212-221.
- Nishikimi M, Rao NA, Yagi K (1972). The occurrence of superoxide anion in the reaction of reduced phenazine methosulfate and molecular oxygen. Biochem. Biophys. Res. Commun., 46(2): 849-854. https://doi.org/10.1016/S0006-291X(72)80218-3
- Nofal ZAE, El-Maghraby AF, Gad MR, Farghaly AA, Ahmed EM (2016). Evaluation of the protective effect of ethanolic extract of Plantago major plant against CCl4 induced genotoxicity and biochemical disturbance in Rat. Egypt. J. Vet. Sci., 47(1): 83-110. https://doi.org/10.21608/ ejvs.2016.1082
- Ohkawa H, Ohishi N, Yagi K (1979). Assay for lipid peroxides in animal tissues by thiobarbituric acid reaction. Anal Biochem., 95(2): 351-358. https://doi.org/10.1016/0003-2697(79)90738-3
- Pandit A, Sachdeva T, Bafna P (2012). Drug-induced hepatotoxicity: A review. J. Appl. Pharm. Sci., 2(5): 233-243. https://doi.org/10.7324/JAPS.2012.2541
- Shin DS, Kim KW, Chung HY, Yoon S, Moon JO (2013). Effect of sinapic acid against carbon tetrachloride-induced acute hepatic injury in rats. Arch. Pharm. Res., 36(5): 626-633. https://doi.org/10.1007/s12272-013-0050-5
- Siegel R, Ma J, Zou Z, Jemal A (2014). Cancer statistics, 2014. CA Cancer J. Clin., 64(1): 9-29. https://doi.org/10.3322/ caac.21208
- Somade OT, Ajayi BO, Olunaike OE, Jimoh LA (2020). Hepatic oxidative stress, up-regulation of pro-inflammatory

cytokines, apoptotic and oncogenic markers following 2-methoxyethanol administrations in rats. Biochem. Biophys. Rep., 24: 100806. https://doi.org/10.1016/j. bbrep.2020.100806

- Upadhyay G, Singh AK, Kumar A, Prakash O, Singh MP (2008). Resveratrol modulates pyrogallol-induced changes in hepatic toxicity markers, xenobiotic metabolizing enzymes and oxidative stress. Eur. J. Pharmacol., 596(1-3): 146-152. https://doi.org/10.1016/j.ejphar.2008.08.019
- Venkatesh P, Dinakar A, Senthilkumar N (2010). Hepatoprotective activity of ethanolic extract of the stems of Anisochilus carnosus against carbon tetrachloride-induced hepatotoxicity in rats. Int. J. Health Res., 3(3): 179-183. https://doi.org/10.4314/ijhr.v3i3.70303
- Yu H, Zheng L, Yin L, Xu L, Qi Y, Han X, Xu Y, Liu K, Peng J (2014). Protective effects of the total saponins from Dioscorea nipponica Makino against carbon tetrachlorideinduced liver injury in mice through suppression of apoptosis and inflammation. Int. Immunopharmacol., 19(2): 233-244. https://doi.org/10.1016/j.intimp.2014.01.019
- Zhang Y, He Y, Yu H, Ma F, Wu J, Zhang X (2015). Liquiritigenin protects rats from carbon tetrachloride induced hepatic injury through PGC-1α pathway. Evid. Based Complement. Altern. Med., 2015: 649568. https:// doi.org/10.1155/2015/649568
- Zhao J, He B, Zhang S, Huang W, Li X (2021). Ginsenoside Rg1 alleviates acute liver injury through the induction of autophagy and suppressing NF-κB/NLRP3 inflammasome signaling pathway. Int. J. Med. Sci., 18(6): 1382-1389. http://doi.org/10.7150/ijms.50919
- Zubair M, Nybom H, Lindholm C, Rumpunen K (2011). Major polyphenols in aerial organs of greater plantain (Plantago major L.), and effects of drying temperature on polyphenol contents in the leaves. Sci. Hortic., 128(4): 523-529. https:// doi.org/10.1016/j.scienta.2011.03.001