# **Research Article**



# Prevalence of Nematode Parasites in Different Birds with Histopathological Changes in the Intestinal Tissue of Common Quail (*Coturnix coturnix* L.) with Special Reference to *Heterakis gallinarum* Schrank, 1788

### Rubab Malik, Nasira Khatoon\* and Samina Waheed

Department of Zoology, University of Karachi, Karachi-75270, Pakistan.

**Abstract** | The present study was conducted to find out the prevalence of nematode parasites in different birds of Karachi, Hyderabad, Jacobabad and to find out the histopathological changes caused by *Heterakis gallinarum* in the intestine of common quail. The overall prevalence of nematodes parasitic infection was 7.48% while the overall intensity was 9.62. The histopathological study revealed complete destruction of villi and crypt glands. The intestine showed heavy infiltration of inflammatory cells. Increase in apparent size of villi with blunt and pointed ends was also observed.

Received | November 11, 2022; Accepted | December 16, 2022; Published | December 26, 2022

\*Correspondence | Nasira Khatoon, Department of Zoology, University of Karachi, Karachi-75270, Pakistan; Email: nasiraparvez.uok@gmail. com

**Citation** | Malik, R., Khatoon, N. and Waheed, S., 2022. Prevalence of nematode parasites in different birds with histopathological changes in the intestinal tissue of common quail (*Coturnix coturnix* L.) with special reference to *Heterakis gallinarum* Schrank, 1788. *Pakistan Journal of Nematology*, 40(2): 120-126.

DOI | https://dx.doi.org/10.17582/journal.pjn/2022/40.2.120.126

Keywords | Prevalence, Histopathological changes, Common quail, Nematode, Heterakis gallinarum

### 

**Copyright**: 2022 by the authors. Licensee ResearchersLinks Ltd, England, UK. This article is an open access article distributed under the terms and conditions of the Creative Commons Attribution (CC BY) license (https://creativecommons.org/licenses/by/4.0/).

### Introduction

Helminths are macroscopic as well as microscopic parasites that can be easily seen with naked eyes in adult form. Infection with these parasites are found in almost every group of vertebrates including the birds acting as definitive hosts for the worms. All these worms are economically and medically important as these metazoans generate pathogenesis. More over a third of the globe's demographic is thought to be infested by one or perhaps more number of helminth parasites (Salazar-Castañon *et al.*, 2014).

Nematodes are an extremely diverse group of animals,

with estimates ranging from 100,000 to 100 million species (Hammond, 1992; Lambshead, 1993; Hugot *et al.*, 2001; Morand *et al.*, 2006). The majority of nematode species are free living and are found in every aquatic and moist terrestrial habitat (Convey and McInnes, 2005) while many are parasitic. Nematode parasites particularly large ones have multiple pathogenicity that includes mechanical damages to mucosa and submucosa, deformation of organs, inflammation, hemorrhage, blockage to the intestinal tract. Other than adult nematodes the migratory larvae cause various damages such as necrosis, hyperplasia, hyper anemia, fibrosis and inflammation at the site of migration. The present study is performed to find out the prevalence and intensity of nematode parasites in different birds of Karachi, Hyderabad, Jacobabad and histopathological changes caused by *Heterakis gallinarum* Schrank, 1788 in the intestine of *Coturnix coturnix* L.

### Materials and Methods

The birds were collected from 2016 to 2019 from Karachi, Hyderabad and Jacobabad. Birds were identified by using hand book of Birds of Pakistan (Roberts, 1991). The birds were dissected in Parasitological Laboratory, Department of Zoology, University of Karachi for examinations of nematode parasites. During internal examination each organ was suspected for all pathological signs of parasitic infections such as change in colour of organ, fluid contents, cysts, tumorous growth, colour and smell of intestinal content. Nematodes were recovered from the lumen of the small intestine. The specimens were transferred to the petri dish containing normal saline with the help of dropper or fine brush. The temporary mount of nematode parasites were made and examined under the microscope. Identification of nematode parasites was done according to Yamaguti (1961) and the relevant research papers for genus required.

For histopathological tissue samples from the infected part of the intestine were fixed in 10% formalin for twenty-four hours. Fixation is essential to maintain the tissue's molecular and structural composition and enhance the absorbance to prevent the staining procedure. After fixation, tissue is processed through dehydrated ethanol series, cleared in xylene, and placed for 24 hours in paraffin wax. The wax infiltrates the tissue's structure, increasing optical differentiation, hardening the tissue, and easier tissue sectioning. Tissue was placed into cavity blocks then melted paraffin wax was applied to the tissue. 6-8 micron thick strips were produced using standard histology methods on slides. For extending the strips, the slides were placed on a hot plate set to 40°C-45°C. Then sections were stained with hematoxylin and eosin. The stainings were used to contrast the component sections of the tissue slice. Then, in each grade, went through a declining series of alcohol (100%-30%) for 5-8 minutes, followed by an ascending series of alcohol (30%-100%) for 5-10 minutes, cleared in clove oil and xylene and mounted with Canada balsam. Microphotographs of permanently mounted tissue slices were obtained with a Nikon photomicroscope.

### **Results and Discussion**

The total 3286 birds were examined includes Gallus domesticus (Chicken), Columba livia (Rock dove), Passer domesticus (House sparrow), Acridotheres tristis (Common myna), Coturnix coturnix (Common quail) and Alectoris chukar (Chukor) and 246 birds found to be infected. 2368 nematode parasites belonging to six species were recovered from the intestine of birds of Karachi, Hyderabad and Jacobabad named Ascaridia columbae Gmelin, 1790, Ascaridia galli (Schrank, 1788) Pal and Ahmed, 1985, Heterakis gallinarum (Schrank, 1788) Pal and Ahmed, 1985, Capillaria spp. Zeder, 1800, Cheilospirura hamulosa Hussain, 1967 and Diplotriaena sp. Railliet et Henry, 1909.

The overall prevalence of nematodes infection was 7.48% while the overall intensity was 9.62. Among Nematodes *Heterakis gallinarum* showed highest prevalence of infection i.e. 28.57% whereas *Heterakis gallinae* was recorded least prevalent species 2.36% (Table 1).

S. No.	Host	Parasitic spp.	Birds examined/ infected	No. of worms	Prevalence %	Intensity
1	Gallus domesticus	Ascaridia galli Heterakis gallinae	254/32 254/6	206 25	12.6 2.36	6.44 4.17
2	Columba livia	Capillaria sp. Ascaridia columbae	760/41 760/61	760 1130	9.08 7.37	18.54 18.52
3	Passer domesticus	<i>Diplotriaena</i> sp.	592/83	190	9.12	2.29
4	Acridotheres tristis	<i>Diplotriaena</i> sp. <i>Capillaria</i> sp.	322/13 322/7	22 21	30.67 30.67	1.69 3
5	Coturnix coturnix	Heterakis gallinarum	7/2	10	28.57	5
6	Alectoris chukar	Cheilospirura hamulosa	15/1	4	14.29	4
Total			3286/246	2368	7.48	9.62

**Table 1:** Prevalence of nematode parasites in different birds of Karachi, Hyderabad and Jacobabad.

December 2022 | Volume 40 | Issue 2 | Page 121



### 

# Histopathological changes in the intestine of common quail (Coturnix coturnix L.)

The histological structure of the quail's intestine is composed of a serosa, muscularis externa, submucosa, and a mucosa which forms villi that project into the lumen. Nematode infection causes enteritis. Current histopathological investigation revealed hemorrhages in mucosa throughout the length of intestine in case of high infestation and few patches in mild infection, degeneration of epithelial cells of the small intestine villi and crypt.

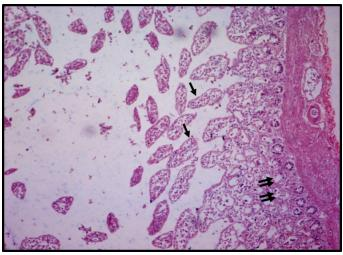

Figure 1: Photomicrograph of intestine showing congestion and fibroid formation of muscularis mucosa, extreme distortion of villi (arrow), crypt glands can be seen emptied (double arrow).

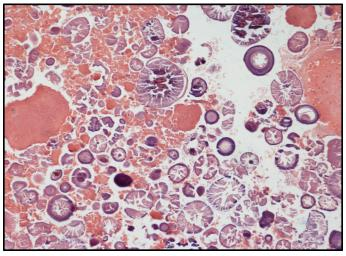

**Figure 2:** Photomicrograph showing a section of intestine with heavy infiltration of mononuclear inflammatory cells.

In Figure 1 intestine showing congestion and fibroid formation of muscularis mucosa, extreme distortion of villi and crypt glands can be seen emptied. Section of intestine showing heavy infiltration of mononuclear inflammatory cell in Figure 2. The infected intestine showing an increase in apparent size of villi with blunt and pointed ends, shrinkage of serosa and muscularis mucosa along with necrotic patches can be seen visible and nerve plexus (Figure 3). In Figure 4 intestine showing the vacuoles, large number of inflammatory cells and complete destruction of villi.

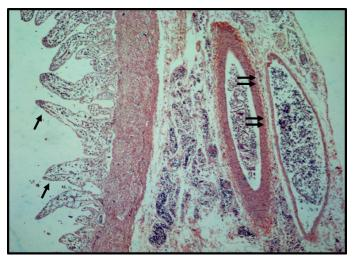

Figure 3: Photomicrograph of intestine showing an increase in apparent size of villi with blunt and pointed ends (arrow), shrinkage of serosa and muscularis mucosa along with necrotic patches can be seen visible and nerve plexus (double arrow).

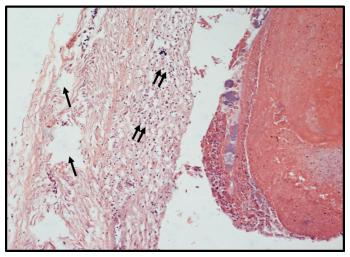

**Figure 4:** Photomicrograph showing the vacuoles (arrow), large number of inflammatory cells (double arrow) and complete destruction of villi.

According to the IUCN Red List, 23 percent of the world's birds are threatened or near-threatened with extinction, and 44 percent have declining populations. Bird extinctions and population reductions are already disrupting important ecosystem processes (IUCN, 2014). According to Bahrami *et al.* (2015) helminths affect vital organs of the body which could



# 

lead to high morbidity and mortality. Radwan (2012) suggested that effects of helminths in birds might be manifested as reduction in their population. Qamar et al. (2017) suggested in his findings that a lot of pigeon deaths have been due to presence of parasitic infection, similar attribution is also given by Santoro et al. (2010) that 18.9% birds were considered to have died of parasitic diseases.

Present study is a part of the helminthological investigation of birds of three areas of Sindh, Pakistan, with the rate of prevalence of infection, intensity and pathological effects on cellular level due to parasitic infection.

Currently Ascaridia columbae reported from pigeon with prevalence rate of 7.37% while Nagwa et al. (2013) reported the same parasite in pigeons from Egypt with an infection rate of 12%. Marques et al. (2007) reported very high prevalence in Pigeon 92.85% from Brazil. Bushra et al. (2017) found new nematode species Cyrnea columbi sp. n. from Columba livia. Ascaridia spp. was reported 6.66% in a study conducted by Khan et al. (2018), they have worked on the parasitic infestation of domestic pigeons of Malakand region, Pakistan.

Currently Ascaridia galli found from chicken and its prevalence was 12.6% while Ola-Fadunsin et al. (2019) found the same species from poultry in Nigeria with the infection rate of 6%. Adang et al. (2014) reported prevalence of A. galli in Chicken 10.7% and in Ducks 0.7% from Nigeria. Ayshia and Wani (2015) observed 30.71% infection of A. galli in chicken from India. Hasan et al. (2018) found A. galli (21.67%) from game birds (Teetar, Budgerigar and Parrot). Gurung and Subedi (2018) reported 21.66% infection of Ascaridia in Pigeon from Nepal.

In present investigation Capillaria sp. was reported from pigeon and common myna with prevalence of 9.08% and 30.67%, respectively. Bahrami et al. (2012) observed *Capillaria columbae* 6% from pigeons in Iran.

Current findings reported Hetarakis gallinarum from common quail with the prevalence of 28.57% and from chicken with the prevalence of 2.36%. Nagwa et al. (2013) found in Turkeys (7.1%) and Ducks (3.4%) from Egypt. Gurung and Subedi (2018) reported in Pigeon (2.50%) from Iran.

Diplotriaena (Raillet and Henry, 1909) is specific parasites of birds found in thoracic and abdominal cavity, in mesenteries, entangled in the coils of intestine, around the heart and under the keel in the body of the birds (Bernardon et al., 2016; Sood and Dang, 1977). In present study *Diplotriaena* sp. was reported from House sparrow and the prevalence was 9.12%. Chandio et al. (2015, 2019) found D. passeri sp. n. from *P. pyrrhonotus* and *P. domesticus* and *D. monticolae* sp. n. from *P. pyrrhonotus* from Pakistan. The genus was also reported from other bird hosts outside the country but very less work has been done on prevalence. D. manipoli (10%) was reported from Garrulus glandarius brandtii by Hong et al. (2019). Rahman et al. (2019) suggested that helminth parasites induce severe histopathological changes in the intestine of birds which is also investigated during the present study. GIT of infected birds cause immune disturbance to the host leading to lethal effect. In present the intestines of common quail was infested with nematode parasites (Heterakis gallinarum) and the most affected parts observed was crypt glands and villi.

According to Hodges (1974) the small intestine of quail shares a similar structure to that seen in the chicken. During study it was observed that leaf like villi lost their connection with the lamina propria while same changes was also observed by Shaikh et

### Pakistan Journal of Nematology

Ola-Fadunsin et al. (2019) found A. galli (6.0%), H. gallinarum (10.2%) and Capillaria sp. (0.8%) in chicken from Nigeria while Berhe et al. (2019) reported the same species from the same host with the prevalence of 68.84%, 74.26% and 51.45%, respectively from Ethiopia. Shaikh et al. (2016) reported Hetarakis sp. (35.76%) and A. galli (32.11%) in chicken from Nigeria. Weir (2016) reported A. galli and H. gallinarum in natural laying hens. He concluded that H. gallinarum was more prevalent than A. galli. Ascaridia spp. and Capillaria spp. was found from Punjab, Pakistan with infection rate of 33.93% and 11.41% in captive birds by Akram et al. (2018).

In present study Cheilospirura hamulosa reported from the gizzard of Chukor; a national bird of Pakistan. The rate of infection was 14.29% while da Silva et al. (2016) found in chicken and Menezes et al. (2003) reported in Pheasants (14.3%) and chicken (26.7%) from Brazil. Ebrahimi et al. (2015) reported in Partridges from Iran with prevalence rate of 30%.

## 

al. (2016) in Columba livia. There is heavy infiltration of macrophages due to Heterakis gallinarum infection, villi changed its size having blunted and pointed ends was also reported by Zghair et al. (2019) in Guinea fowl. The common findings were hyperplasia, inflammation, vacuolation, destruction of lamina propria were observed which has also been observed by Sheikh et al. (2016) in pigeon and Tsai et al. (1992) in passerine bird. Butt et al. (2016) described the pathology of chicken infected by H. gallinarum and observed the destruction of intestinal gland and necrosis of lamina propria.

### **Conclusions and Recommendations**

There is not enough literature is available on the prevalence and association of helminth parasites with their avian host in Pakistan. Helminths are macroscopic as well as microscopic parasites found in almost every group of vertebrates including the birds acting as definitive hosts for the worm. All these worms are economically and medically important as these metazoans generate pathogenesis. Helminths affect vital organs of the body which could lead to reduction in their population, high morbidity and mortality. Further studies are required for the prevalence of helminth parasitic species and histopathological changes caused by them.

### Novelty Statement

The present study would provide information about the prevalence of nematode parasites in different birds and intestinal damages caused by nematode *Heterakis gallinarum* worldwide in distribution in common quail. Common quail is economically important bird because both the bird and their eggs provide food for humans.

### Author's Contribution

**RM:** Did collection and prepared the slides. **NK:** Studied the histopathological slides. **SW:** Prepared the manuscript.

*Conflict of interest* The authors have declared no conflict of interest.

### References

Adang, K.L., Asher, R. and Abba, R., 2014.

December 2022 | Volume 40 | Issue 2 | Page 124

Gastrointestinal helminths of domestic chickens *Gallus gallus domestica* and Ducks *Anas platyrhynchos* slaughtered at Gombe Main Market, Gombe State, Nigeria. Asian J. Poult. Sci., 8(2): 32-40. https://doi.org/10.3923/ ajpsaj.2014.32.40

- Akram, M.Z., Zaman, M.A., Jalal, H., Yousaf, S., Khan, A.Y., Farooq, M.Z., Rehman, T.U., Sakandar, A., Qamar, M.F. and Bowman, D.D., 2018. Prevalence of gastrointestinal parasites of captive birds in Punjab, Pakistan. Pak. Vet. J., 39(1): 132-134. https://doi.org/10.29261/ pakvetj/2018.123
- Ayshia, A. and Wani, S.A., 2015. Endohelminth parasites of domestic fowl (*Gallus domesticus*) in Doda district of Jammu and Kashmir State, India. J. Indian Vet. Assoc., 13(1): 39-42.
- Bahrami, A.M., Dastgheib, M. and Shaddel, M., 2015. Study of parasitic infection and its histological changes in a bird. Annls Milit. Health Sci. Res., 13(3): 86-91.
- Bahrami, A.M., Monfared, A.L., and Razmjoo, M., 2012. Pathological study of parasitism in racing pigeons. An indication of its effects on community health. Afr. J. Biotechnol., 11(59): 12364-12370. https://doi.org/10.5897/ AJB11.3631
- Berhe, M., Mekibib, B., Bsrat, A. and Atsbaha, G., 2019. Gastrointestinal helminth parasites of chicken under different management system in Mekelle Town, Tigray Region, Ethiopia. J. Vet. Med., 2019: Article ID 1307582. https://doi. org/10.1155/2019/1307582
- Bernardon, F.F., Soares, T.A.L., Vieira, T.D. and Müller, G., 2016. Helminths of *Molothrus bonariansis* (Gmelin, 1789) (Passeriformes: Icteridae) from Southernmost Brazil. Rev. Bras. Parasitol. Vet., 25(3): 279-285. https:// doi.org/10.1590/S1984-29612016042
- Bushra, S., Das, S.N., Ghazi, R.R. and Khan, A., 2017. *Cyrnea columbi* sp.n. (Nematoda: Spiruroidea) first and new report of the genus from an avian host *Columba livia* (Domestic pigeon) in Sindh, Pakistan. Pak. J. Parasitol., 63: 15-31.
- Butt, Z., Memon, S.A. and Shaikh, A.A., 2016. Pathology of *Heterakis gallinarum* in the ceca of naturally infected chicken (*Gallus domesticus*). Pure Appl. Biol., 5(4): 815-821. https://doi. org/10.19045/bspab.2016.50102
- Chandio, I., Dharejo, A.M., Khan, M.M. and Naz,

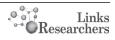

### Pakistan Journal of Nematology

### 

S., 2019. New host record for the *Diplotriaena moticolae* (Filariidae: Nematoda) from the thoracic cavity of *Passer pyrrhonotus*, Blyth 1845, (Passeridae: Passerriformes) in Larkana, Sindh, Pakistan. Pure Appl. Biol., 8(1): 580-584. https://doi.org/10.19045/bspab.2018.700219

- Chandio, I., Dharejo, A.M., Naz, S. and Khan, M.M., 2015. New species of Genus *Diplotriaena* Railliet and Henry, 1909 (Filariidae: Nematoda) from *Passer domesticus* Linnaeus and P. pyrhonotus Blyth (Passeridae: Passeriformes) in Jamshoro, Sindh, Pakistan. Turk. Parazitol. Derg., 39(4): 265-269. https://doi.org/10.5152/ tpd.2015.4231
- Convey, P. and McInnes, S.J., 2005. Exceptional tardigrade-dominated ecosystems in Ellsworth Land, Antarctica. Ecology, 86(2): 519-527. https://doi.org/10.1890/04-0684
- da Silva, G.S., Romera, D.M., Fonseca, L.E.C., and Meireles, M.V., 2016. Helminthic parasites of chickens (*Gallus domesticus*) in different regions of Sãu Paulo State, Brazil. Rev. Braz. Sci. Avi., 18(1): 163-168. https://doi. org/10.1590/18069061-2015-0122
- Ebrahimi, M., Rouhani, S., Mobedi, I., Rostami, A., Khazan, H. and Ahoo, M.B., 2015. Prevalence and morphological characterization of Cheilospirura hamulosa, Diesing, 1861 (Nematoda: Acuarioidea), from partridges in Iran. J. Parasitol. Res., 2015: 569340. https:// doi.org/10.1155/2015/569340
- Gmelin, J.F., 1790. Systema naturae, etc., part 6, Vermes, 3021-3910 Lipsiae.
- Gurung, A. and Subedi, R.J., 2018. Prevalence of gastrointestinal parasites of pigeons (*Columba* sp. Linnaeus, 1758) in three temples of Pokhara valley, Nepal. J. Nat. Hist. Mus., 30: 287-293. https://doi.org/10.3126/jnhm.v30i0.27604
- Hammond, P., 1992. Species Inventory. In: (ed. Groombridge, B.) Global biodiversity, Springer, Dordrecht, the Netherlands, pp. 17-39. https://doi.org/10.1007/978-94-011-2282-5\_4
- Hasan, T., Mazumder, S., Hossan, M.M., Hossain, M.S., Begum, N. and Paul, P., 2018. Prevalence of parasitic infections of game birds in Dhaka city corporation, Bangladesh. Bangl. J. Vet. Med., 16(1): 1-6. https://doi.org/10.3329/ bjvm.v16i1.37366
- Hodges, R.D., 1974. Histology of the fowl. Academic Press Inc. pp. 648.

Hong, E.J., Ryu, S.Y., Chae, J.S., Kim, H.C., Park, J.,

Cho, J.G., Choi, K.S., Yu, D.H. and Park, B.K., 2019. Description of *Diplotriaena manipoli* (Nematoda: Diplotriaenoidea) detected in the body cavity of *Garrulus glandarius brandtii* from Republic of Korea. J. Vet. Clin., 36(3): 133-138. https://doi.org/10.17555/jvc.2019.06.36.3.133

- Hugot, J.P., Baujard, P. and Morand, S., 2001. Biodiversity in helminths and nematodes as a field of study: An overview. Nematology, 3(3): 199-208. https://doi. org/10.1163/156854101750413270
- Hussain, M.Z., 1967. Influence of different forms of management on the incidence of helminth parasites in poultry. Pak. J. Sci., 19: 114-117.
- IUCN, 2014. The IUCN red list of threatened species. Version 2014.3. http://www.iucnredlist. org. accessed 21 December 2014.
- Khan, W., Gul, S., Gul, M., and Kamal, M., 2018. Prevalence of parasitic infestation in domestic pigeons at Malakand region, Khyber Pakhtunkhwa, Pakistan. Int. J. Biosci., 12(4): 1-7. https://doi.org/10.12692/ijb/12.4.1-7
- Lambshead, P.J.D., 1993. Recent developments in marine benthic biodiversity research. Oceanis, 19: 5-24.
- Marques, S.M., De Cuadros, R.M., Da Silva, C.J. and Baldo, M., 2007. Parasites of pigeons (*Columba livia*) in urban areas of lages, Southern Brazil. Parasitol. Latinoam., 62: 183-187. https://doi.org/10.4067/S0717-77122007000200014
- Menezes, R.C., Trotelly, R., Gomes, D.C. and Pinto, R.M., 2003. Pathology and frequency of *Cheilospirura hamulsa* (Nematoda, Acurarioidea) in Galliformes hosts from backyard flocks. Avian Pathol., 32(2): 151-156. https://doi. org/10.1080/030794502/000071623
- Morand, S., Bouamer, S. and Hugot, J.P., 2006. Nematodes. In: Micromammals and macroparasites (eds. Morand, S., Krasnov, B.R., and Poulin, R.). Springer, Tokyo. pp. 63-79. https://doi.org/10.1007/978-4-431-36025-4\_4
- Nagwa, E.A., Loubna, M.A., El-Madawy, R.S. and Toulan, E.I., 2013. Studies on helminthes of poultry in Gharbia Governorate. Benha Vet. Med. J., 25(2): 139-144.
- Ola-Fadunsin, S.D., Uwabujo, P.I., Sanda, I.M., Ganiyu, I.A., Hussain, K., Rabiu, M., Elelu, N. and Alayande, M.O., 2019. Gastrointestinal helminths of intensively managed poultry



Pakistan Journal of Nematology

### 

in Kwara Central, Kwara State, Nigeria: Its diversity, prevalence, intensity and risk factors. Vet. World, 12(3): 389-396. https://doi.org/10.14202/vetworld.2019.389-396.

- Pal, R.A. and Ahmed, K.N., 1985. A survey of intestinal helminths of poultry in some districts of the Punjab and N.W.F.P. Pak. J. Zool., 17(2): 193-200.
- Qamar, M.F., Butt, A., Ehtisham-ul-Haque, S. and Zaman, M.A., 2017. Attributable risk of Capillaria species in domestic pigeons (*Columba livia domestica*). Arq. Bras. Med. Vet. Zootec., 69(5): 1172-1180. https://doi. org/10.1590/1678-4162-7829
- Radwan, N.A., 2012. Pathology induced by *Sphaerirostris picae* (Acanthocephala, Centrorhynchidae) in the intestine of hooded crow *Corvus corone cornix* (Aves: Corvidae) from North Delta of Egypt. Life Sci. J., 9(3): 48-56.
- Rahman , M.M.I.A., Tolba, H.M.N. and Abdel-Ghany, H.M., 2019. Ultrastructure, morphological differentiation and pathological changes of *Ascaridia species* in pigeons. Adv. Anim. Vet. Sci., 7(2): 66-72. https://doi. org/10.17582/journal.aavs/2019/7.2.66.72
- Railliet, A. and Henry, A., 1909. Une seconde especie d'oesophagostome parasite de l'homme. Bull. Soc. Pathol. Exot., 2(10): 643-649.
- Roberts, T.J., 1991. The birds of Pakistan: Passeriformes: Pittas to buntings. Vol. 2. Oxford University Press, USA.
- Salazar-Castañon, V.H., Legorreta-Herrera, M. and Rodriguez-Sosa, M., 2014. Helminth parasites alter protection against Plasmodium infection. Biomed. Res. Int., 2014: 913696. https://doi.org/10.1155/2014/913696
- Santoro, M., Tripepi, M., Kinsella, J.M., Panebianco, A. and Mattiucci, S., 2010. Helminth infestation in birds of prey (Accipitriformes

and Falconiformes) in Southern Italy. Vet. J., 186(2010): 119-122. https://doi.org/10.1016/j. tvjl.2009.07.001

- Schrank, F.P., 1788. Verzeichniss der bisher hinlänglich bekannten Eingeweidewürmer, nebst einer Abhandlung über ihre Anverwandtschaften. München. pp. 116.
- Shaikh, F., Ursani, T.J., Naz, S., Dhiloo, K.H. and Solangi, A.W., 2016. Histopathological changes in the intestine of infected pigeon (*Columbia livia*) naturally infected with helminth parasites from Hyderabad, Sindh, Pakistan. Sci. Int. (Lahore), 28(6): 5273-5275.
- Sood, M.L. and Dang, H.R., 1977. A note on the *Diplotriaena bhamoensis* (Parona, 1889) (Nematoda: Filariidae) infection in birds. Folia Parasitol., 24(4): 376.
- Tsai, S.S., Hirai, K. and Itakura, C., 1992. Histopathological survey of protozoa, helminths and acarids of imported and local psittacine and passerine birds in Japan. Jpn. J. Vet. Res., 40(4): 161-174.
- Weir, B.R., 2016. Studies on the prevalence and control of parasitic helminths in Natural laying hens. Animal Science Undergraduate Honors Theses. University of Arkansas, Fayetteville. pp. 22.
- Yamaguti, S., 1961. Systema helminthum. Volume III. The nematodes of vertebrates. Part I and II. Interscience Publishers, Inc., New York. pp. 1261.
- Zeder, J.G.H., 1800. Erster Nachtrag zur Naturgeschichte der Eingeweidewürmer mit Zufässen und Anmerkungen herausgegeben. Leipzig. pp. 320.
- Zghair, F.S., Khaleel, I.M. and Nsaif, R.H., 2019. Histomorphological and histometrical study of small intestine of the Guinea Fowl, *Numidia meleagris.* Biochem. Cell. Arch., 19(2): 3647-3652.